

## PSORIASIS

### VULVAL PSORIASIS

Well demarcated erythema with scale over labia majora and mons pubis. Post inflammatory hypopigmentation is also visible particularly on the left labium majus.



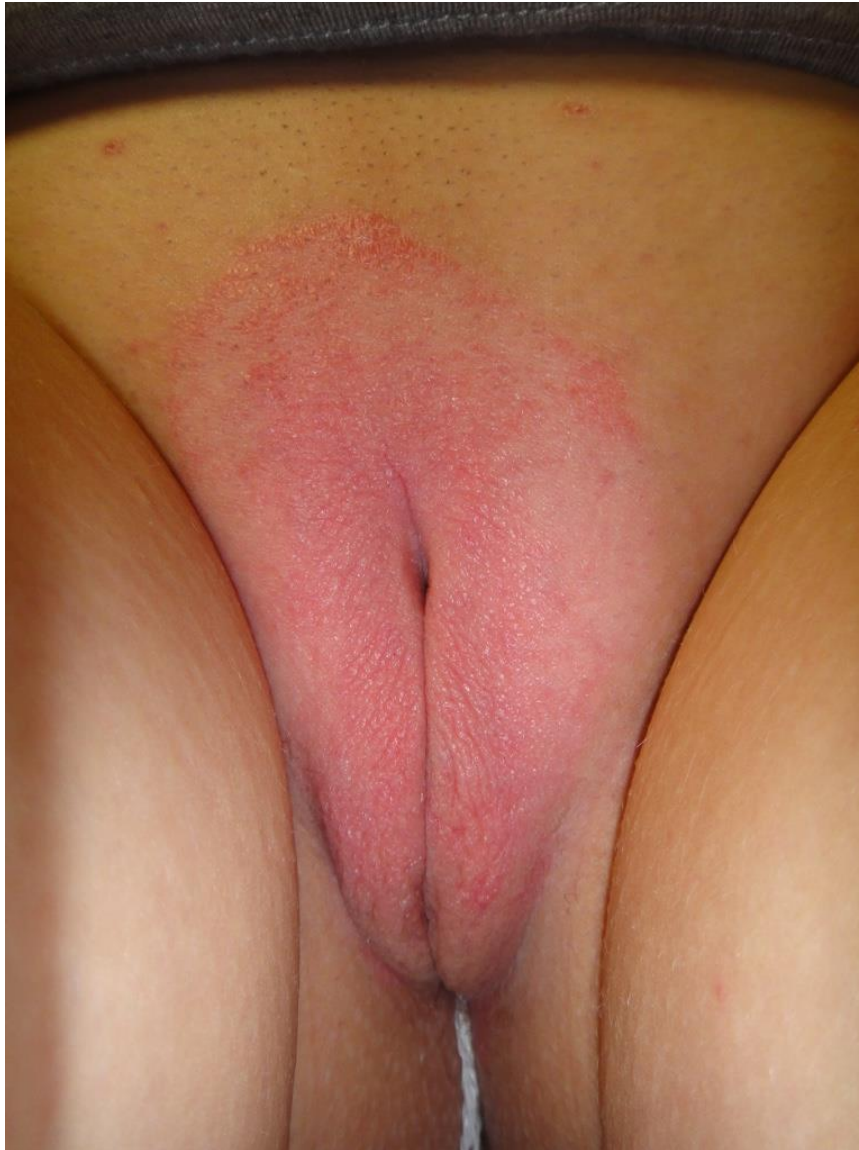

*Image subject to copyright - reprinted with kind permission of the owner*