

PSORIASIS

VULVAL AND PERIANAL PSORIASIS

Well demarcated livid erythema involving entire vulva, extending to perianal area.



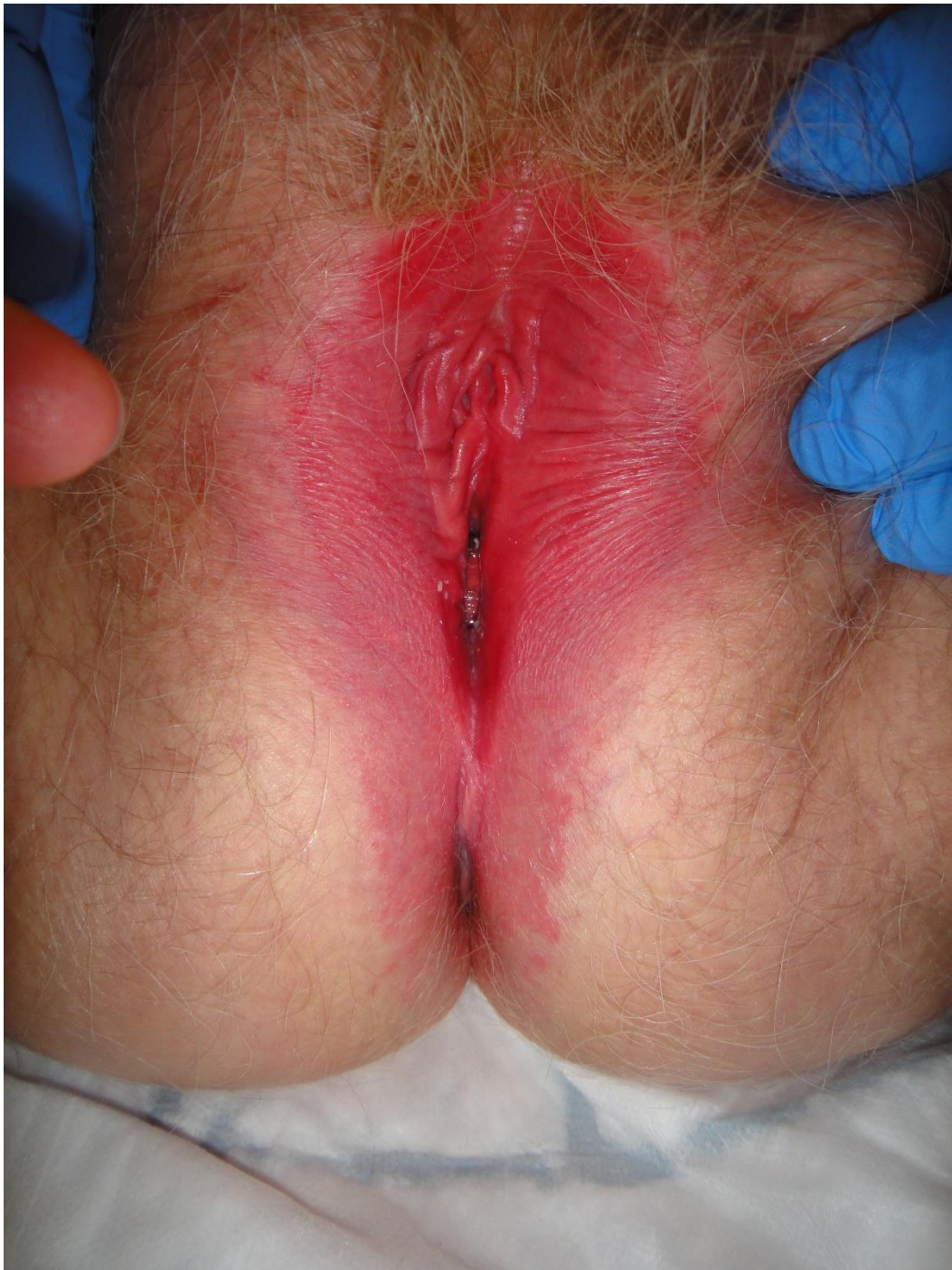

Image subject to copyright - reprinted with kind permission of the owner