

PSORIASIS

FLEXURAL PSORIASIS (SUBMAMMARY)

Well demarcated area of erythema in submammary fold. The typical silvery scales of psoriasis are lost in flexural sites. There is a small fissure visible medially.



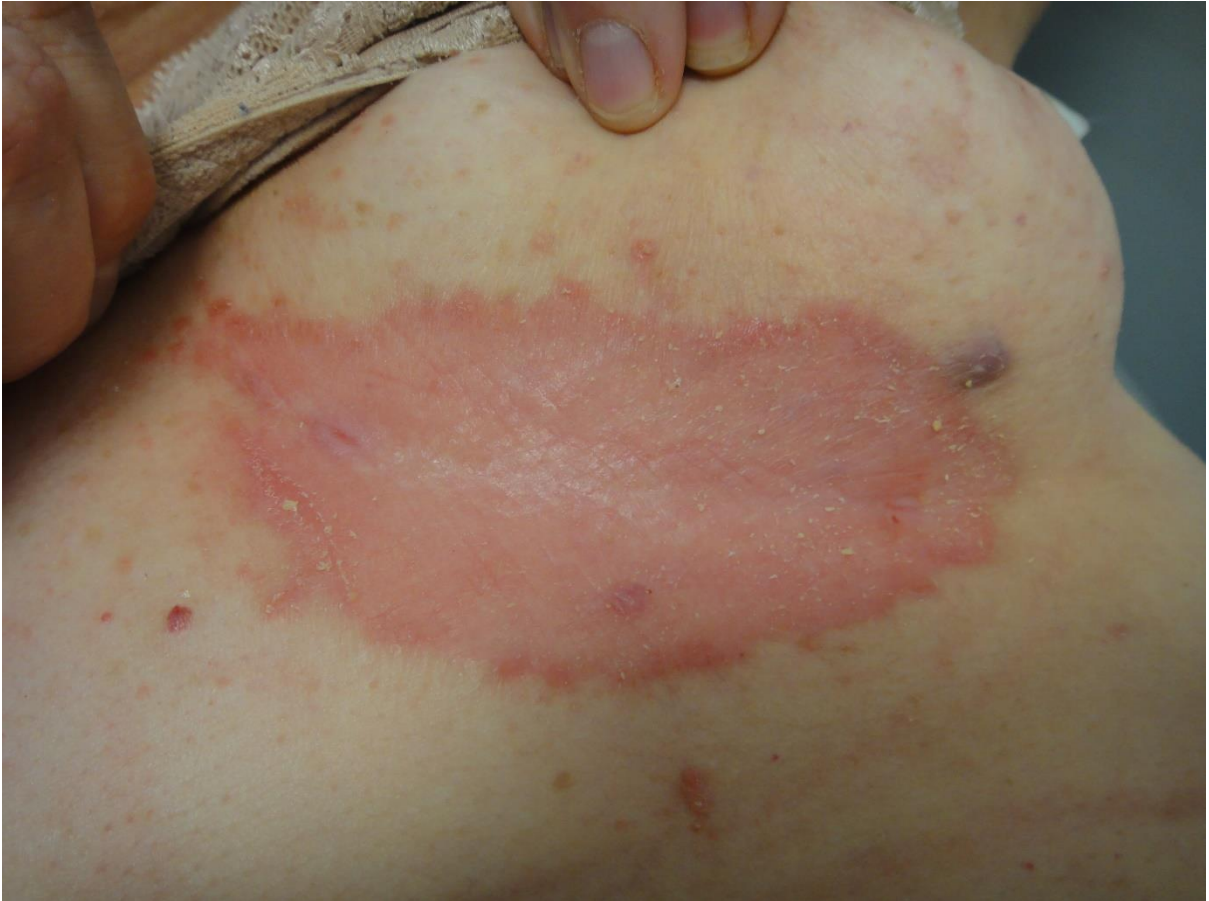

Image subject to copyright - reprinted with kind permission of the owner