

VULVAL PSORIASIS

PSORIASIS

Erythematous, scaly, symmetrical plaques over medial thighs, crural folds, labia majora, mons pubis and lower abdominal fluid.



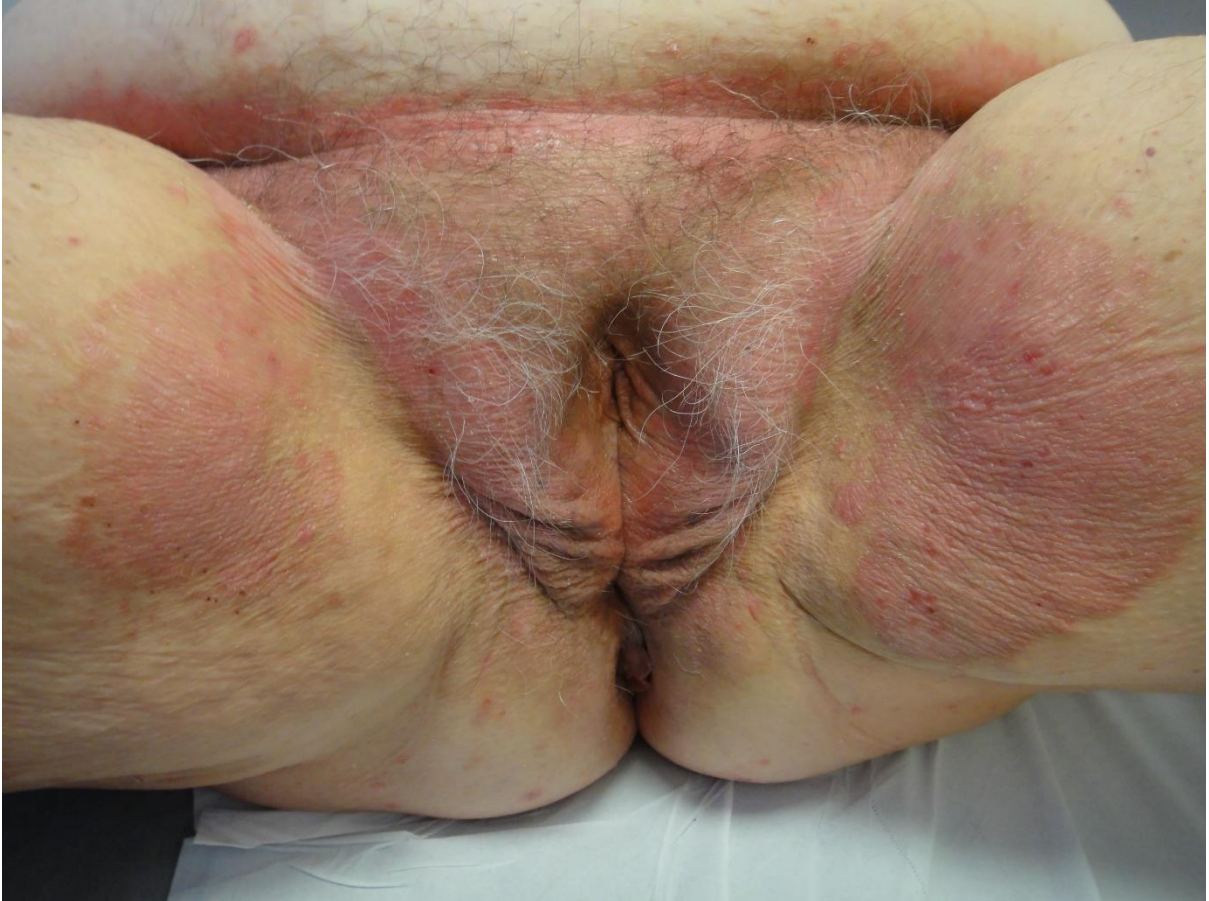

Image subject to copyright - reprinted with kind permission of the owner