

## VULVAL DERMATITIS

### LICHENIFIED ECZEMA / LICHEN SIMPLEX CHRONICUS

Lichenification (thickening) of the left labium majus with excoriations (scratch marks).



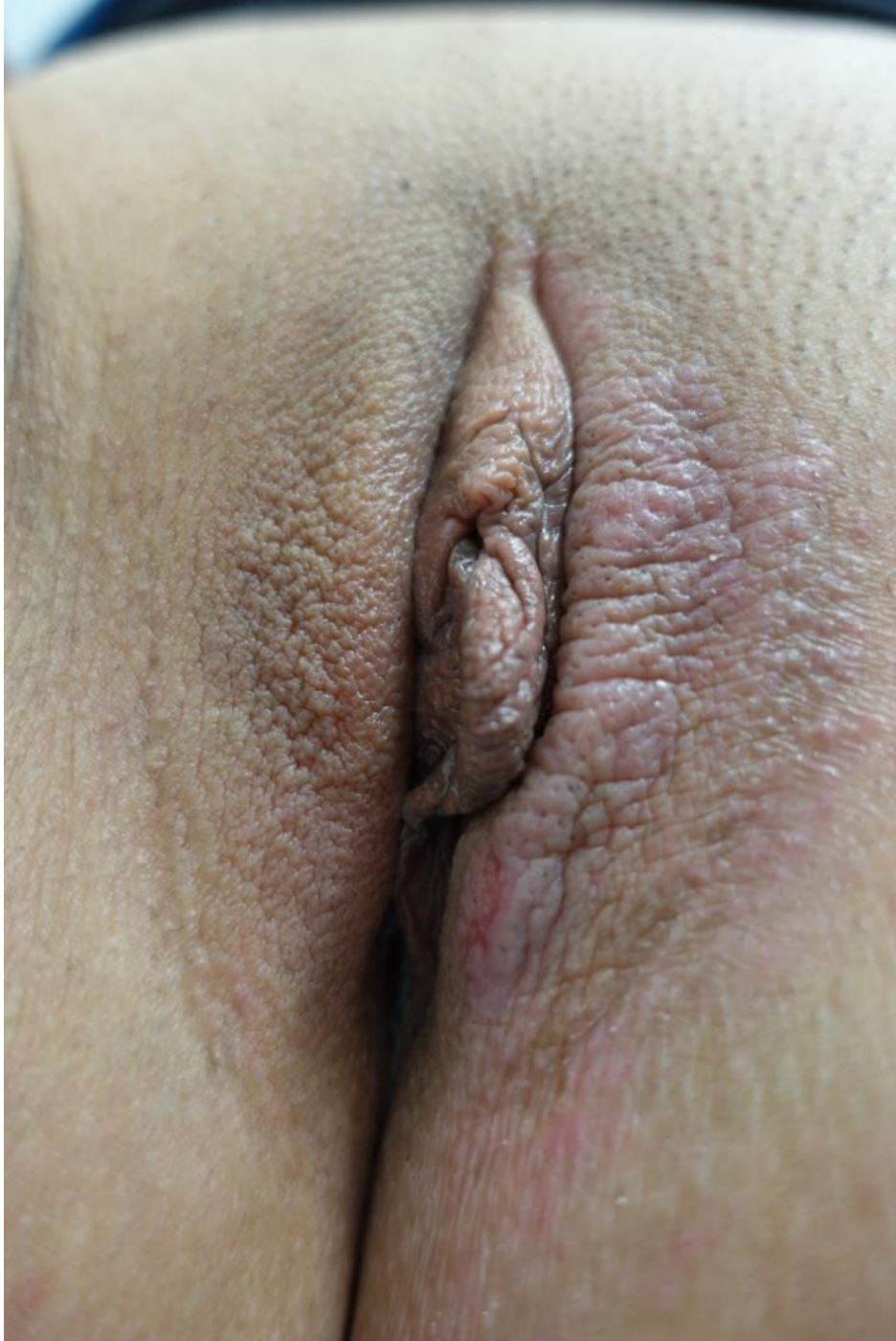

*Image subject to copyright - reprinted with kind permission of the owner*