

VULVAL DERMATITIS

VULVAL FISSURE

Linear split/fissure on the right fourchette/perineum.



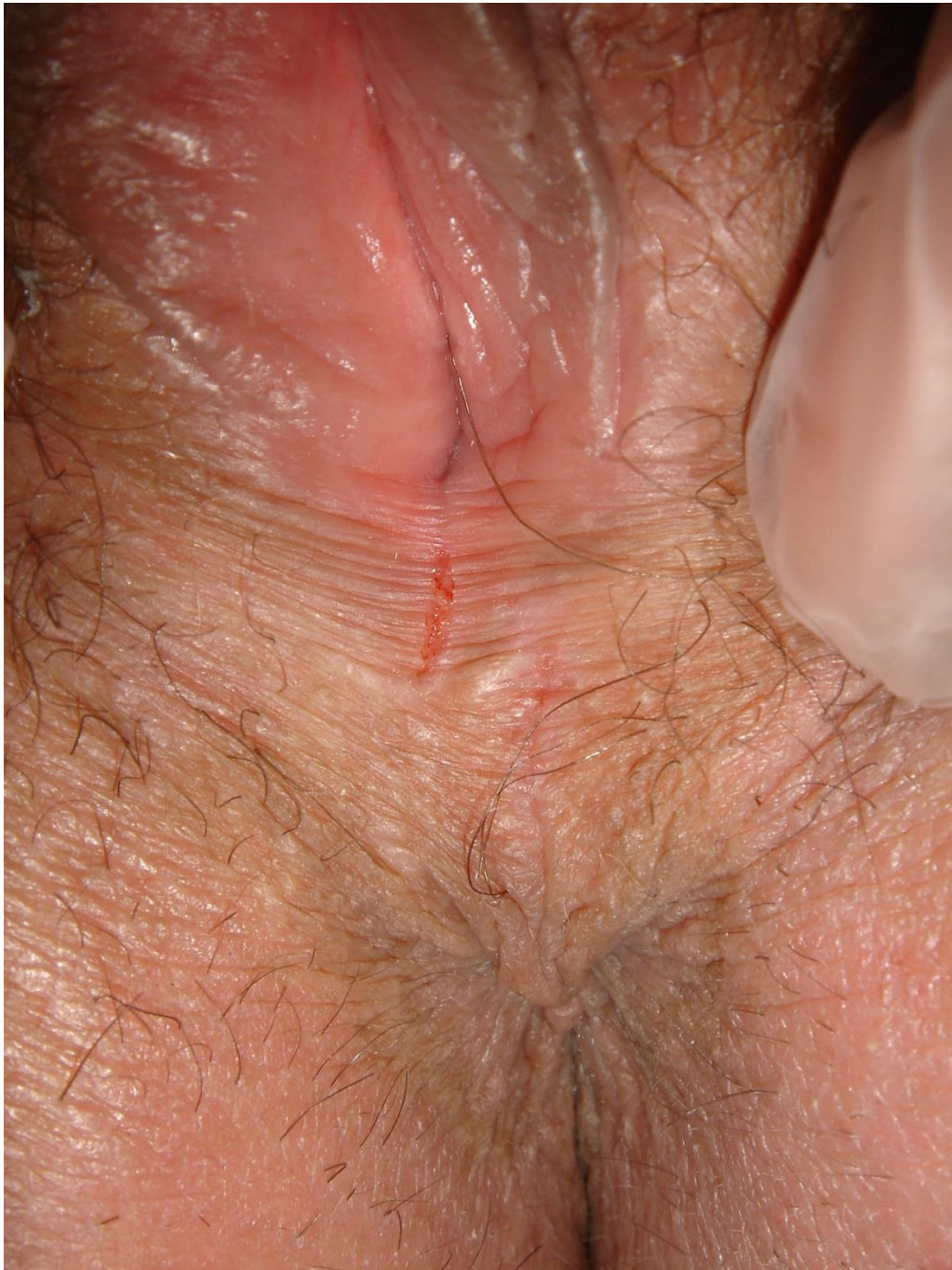

Image subject to copyright - reprinted with kind permission of the owner