

VULVAL DERMATITIS

IRRITANT CONTACT DERMATITIS FROM AN EMOLLIENT CONTAINING ANTISEPTIC

Marked erythema over medial buttocks with superficial desquamation.
Contact dermatitis can be irritant or allergic.



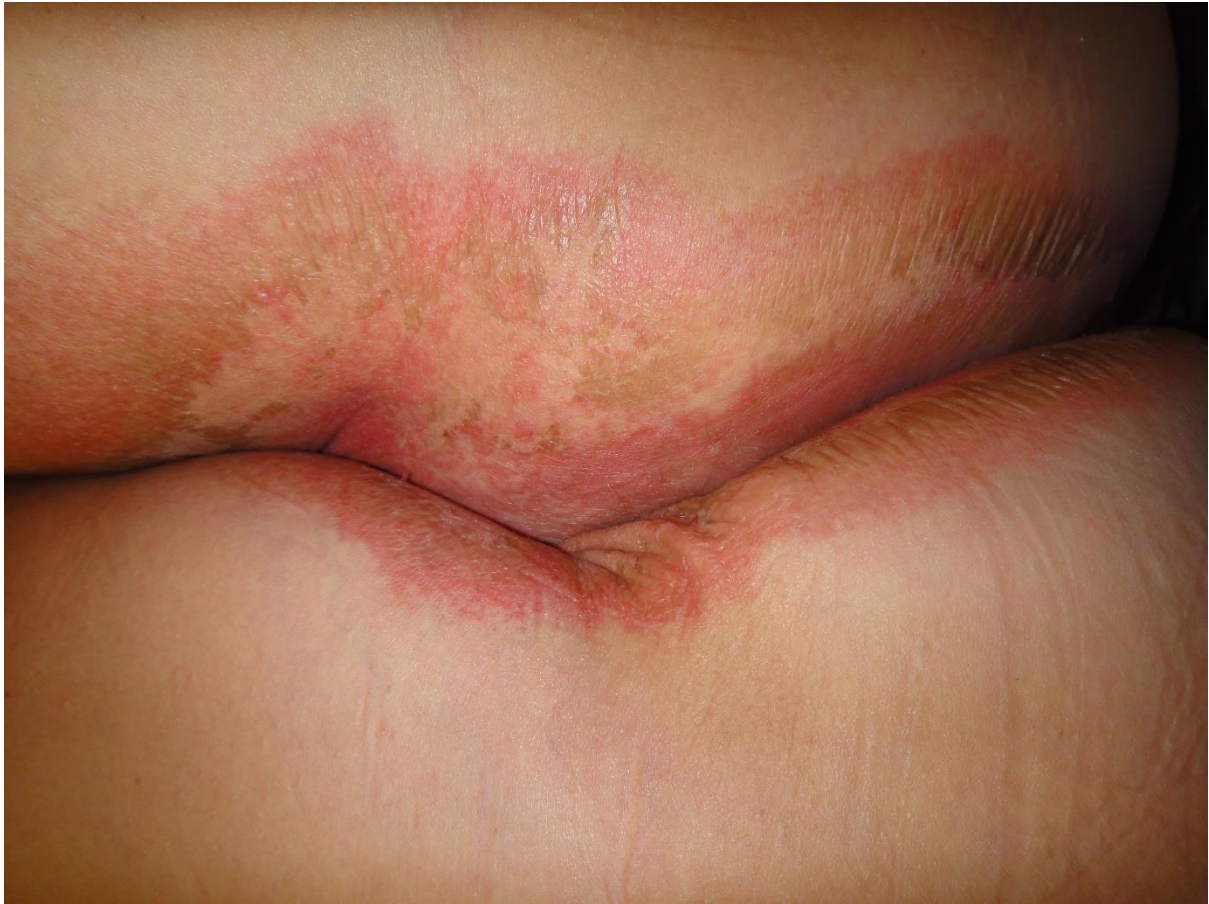

Image subject to copyright - reprinted with kind permission of the owner