

## VULVAL DERMATITIS

### ECZEMA (DERMATITIS) WITH LICHENIFICATION

Lichenification (thickening) of the left crural fold.  
Lichenification and excoriations (scratch marks) in interlabial sulci and left labium minus.  
Fissure or deep excoriation right of perineum.



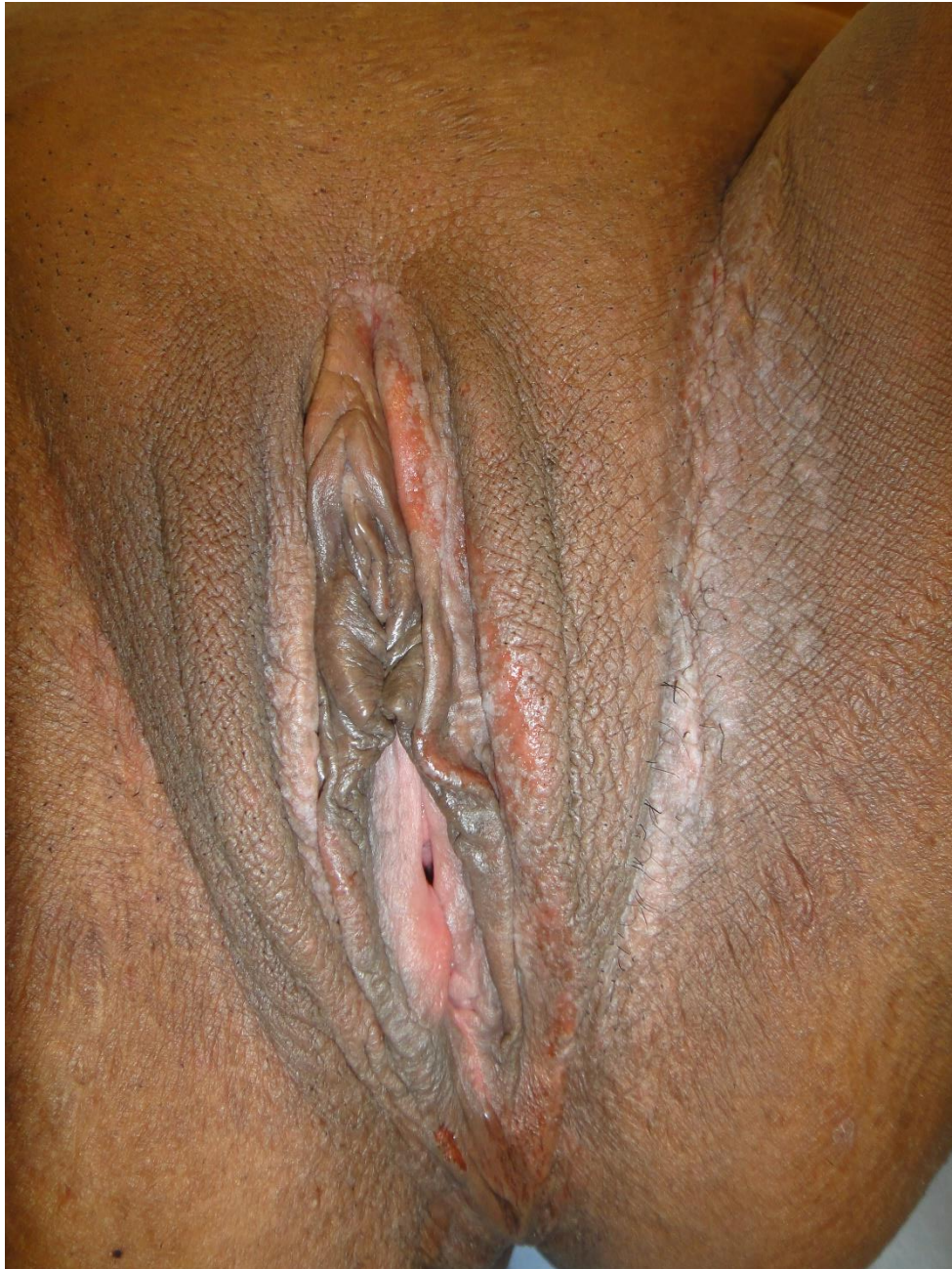

*Image subject to copyright - reprinted with kind permission of the owner*