

VULVAL DERMATITIS

PERIANAL FISSURING

Perianal erythema with fissures visible at 11 o'clock, 2 o'clock and 6 o'clock.



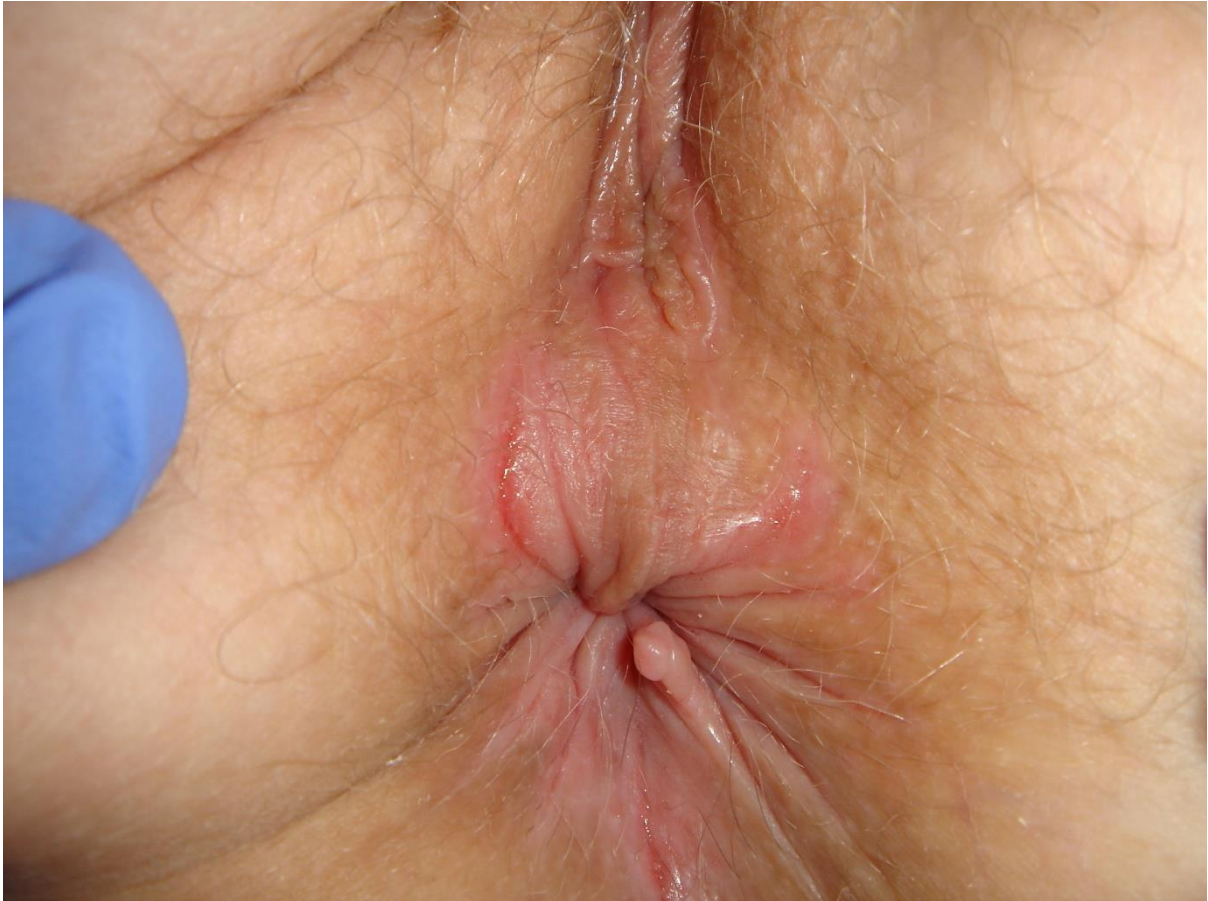

Image subject to copyright - reprinted with kind permission of the owner