

VULVAL DERMATITIS

LICHENIFIED ECZEMA / LICHEN SIMPLEX CHRONICUS

Lichenification (thickening) of the labia majora with excoriations (scratch marks).
Lichenification occurs as a result of repeated scratching and is a sign of chronic (long term) eczema.



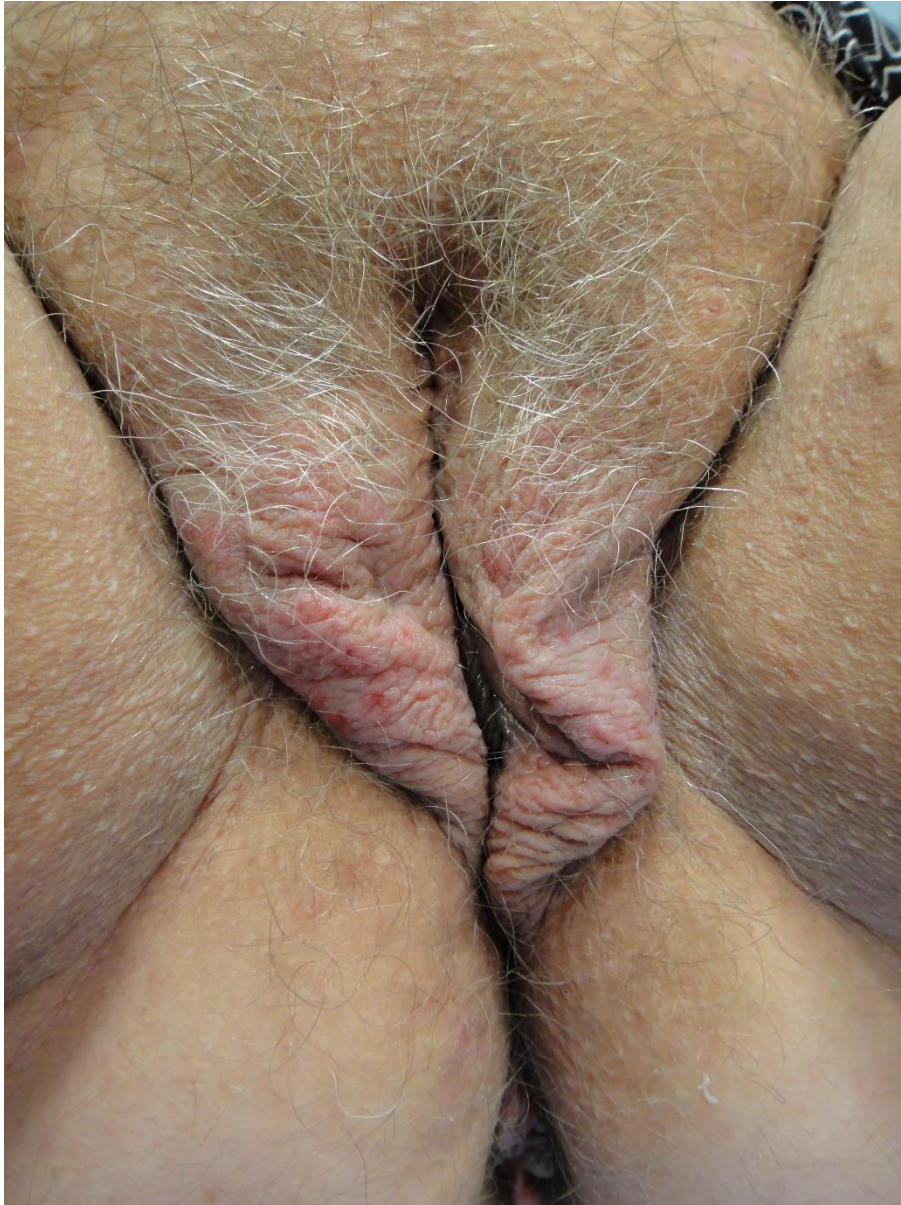

Image subject to copyright - reprinted with kind permission of the owner