

VULVAL CANCER

RADIOTHERAPY EFFECT ON THE VULVAL POST VULVECTOMY FOR VULVAL CANCER

Widespread scarring post vulvectomy, with telangiectasia over the vulva and mons pubis.



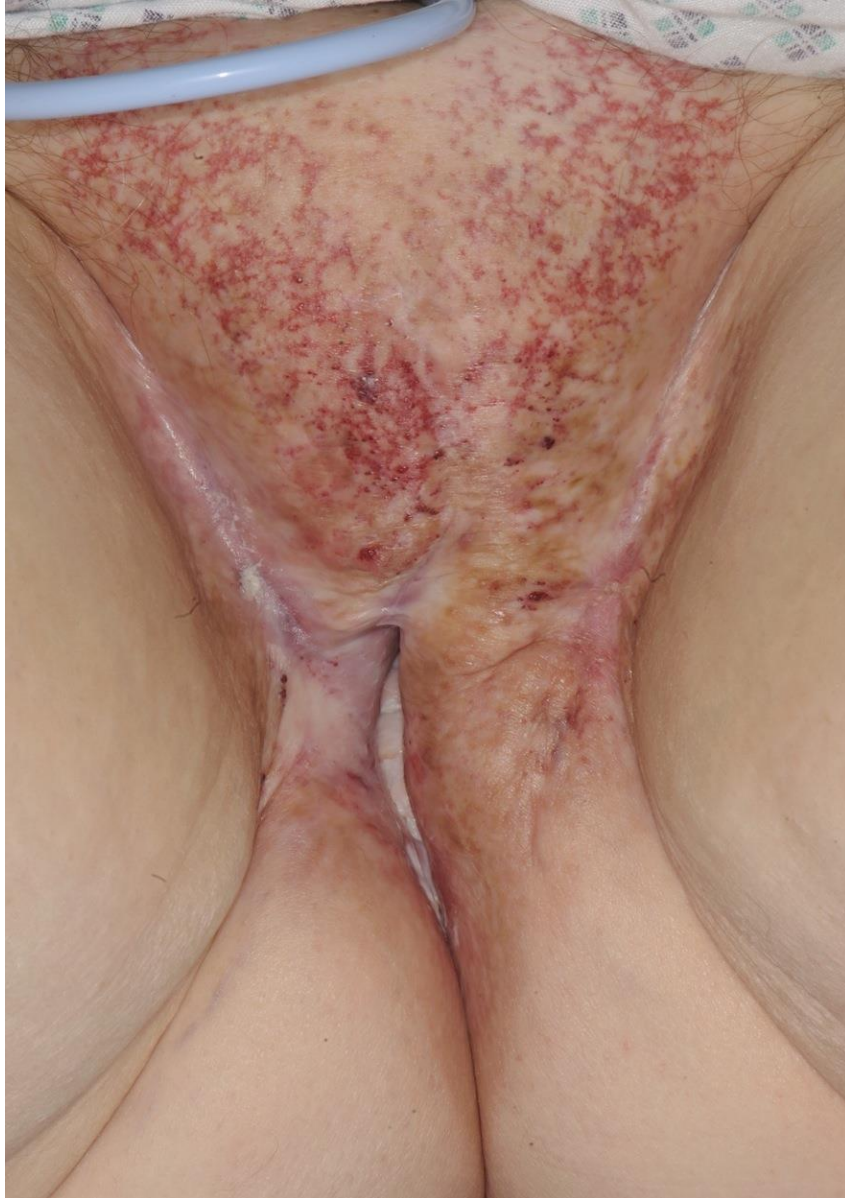

Image subject to copyright - reprinted with kind permission of the owner