

VULVAL CANCER

VULVAL CANCER AND LICHEN SCLEROSUS

A 2cm well demarcated nodular lesion (cancer) on the right labia with background lichen sclerosis.



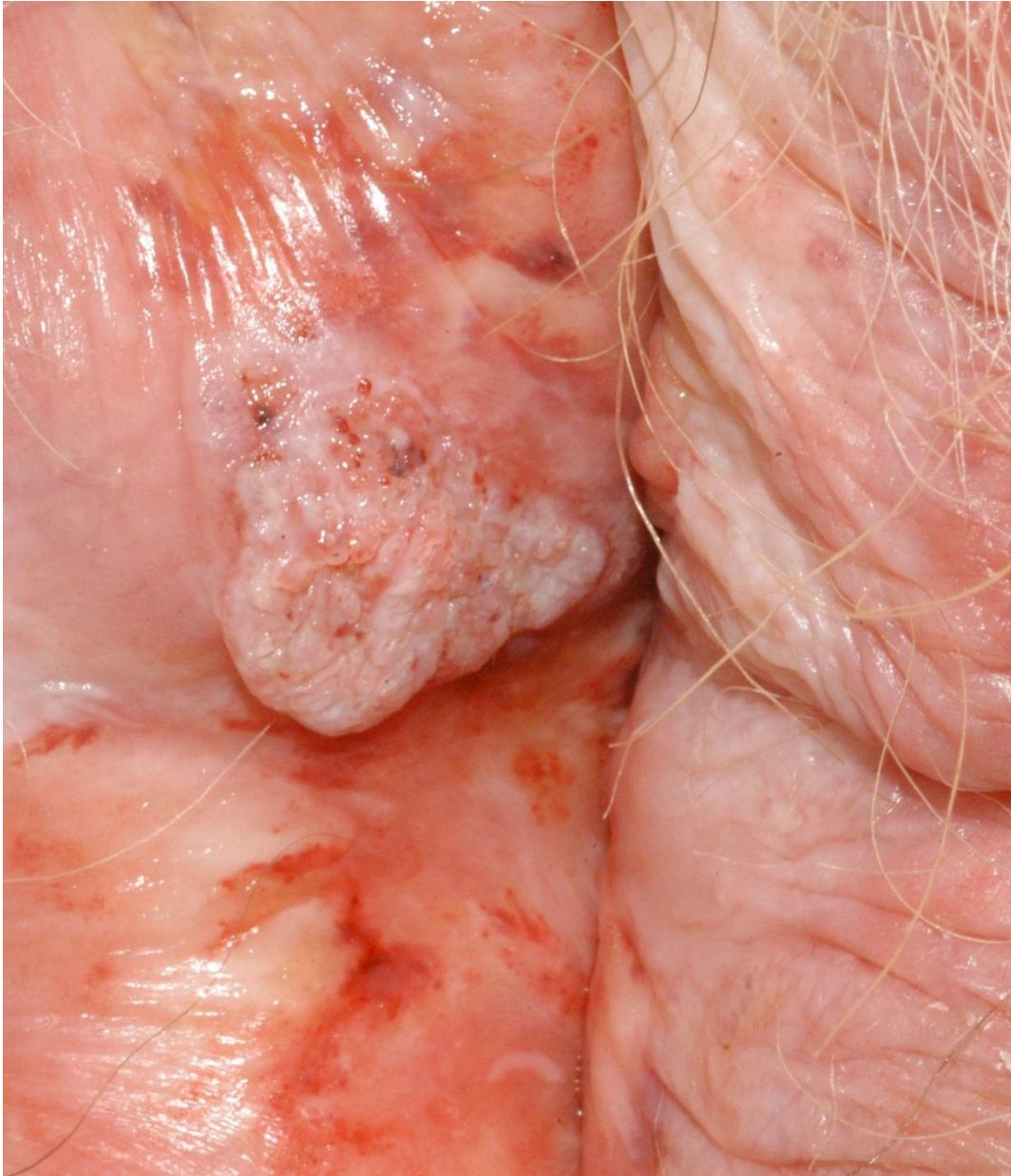

Image subject to copyright - reprinted with kind permission of the owner