

VULVAL CANCER

PERINEAL VULVAL CANCER AND LICHEN SCLEROSUS AND PLANUS

Widespread, whitening, ecchymosis and anatomical loss. Glazed erythema left side of the vulval vestibule. Perineal, well defined suspicious induration. Small posterior vaginal wall prolapse.



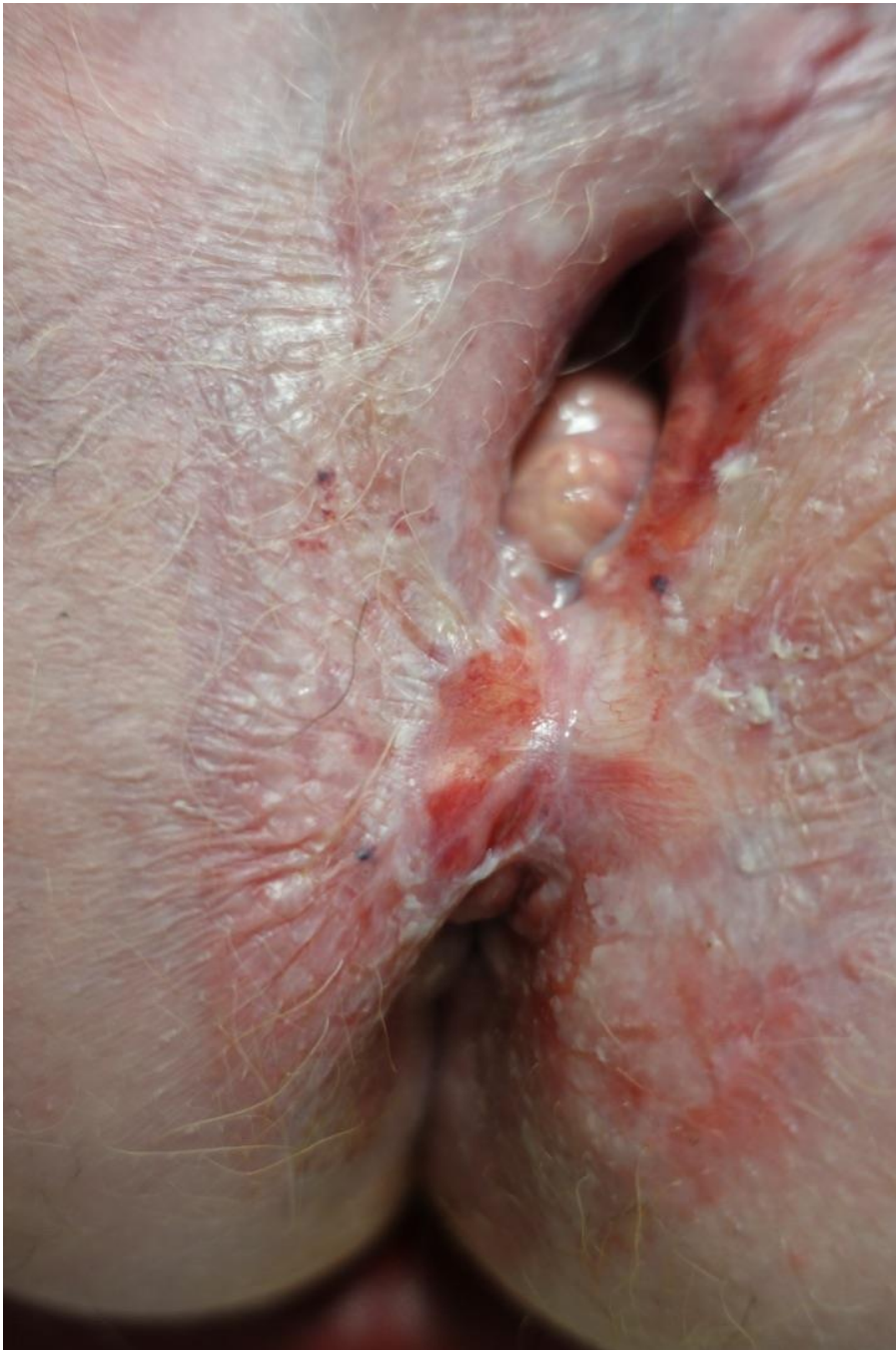

Image subject to copyright - reprinted with kind permission of the owner