

VULVAL CANCER

VULVAL CANCER AND LICHEN SCLEROSUS

A small ulcerated lesion (cancer) on the lower aspect of the perineum close to the anus with background whitening.



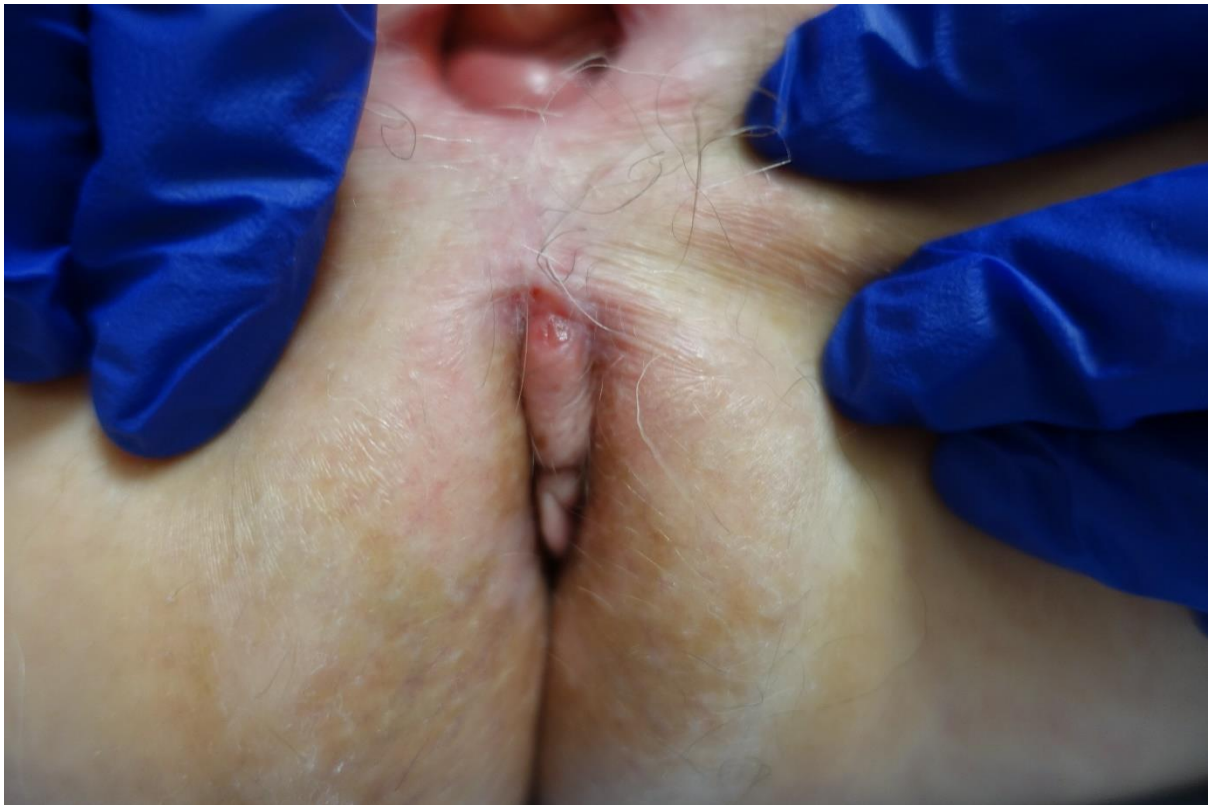

Image subject to copyright - reprinted with kind permission of the owner