

## VULVAL CANCER

### VULVAL CANCER AND LICHEN SCLEROSUS

A 1cm well demarcated ulcerated lesion (cancer) under the clitoral hood with clitoral hood fusion and whitening.



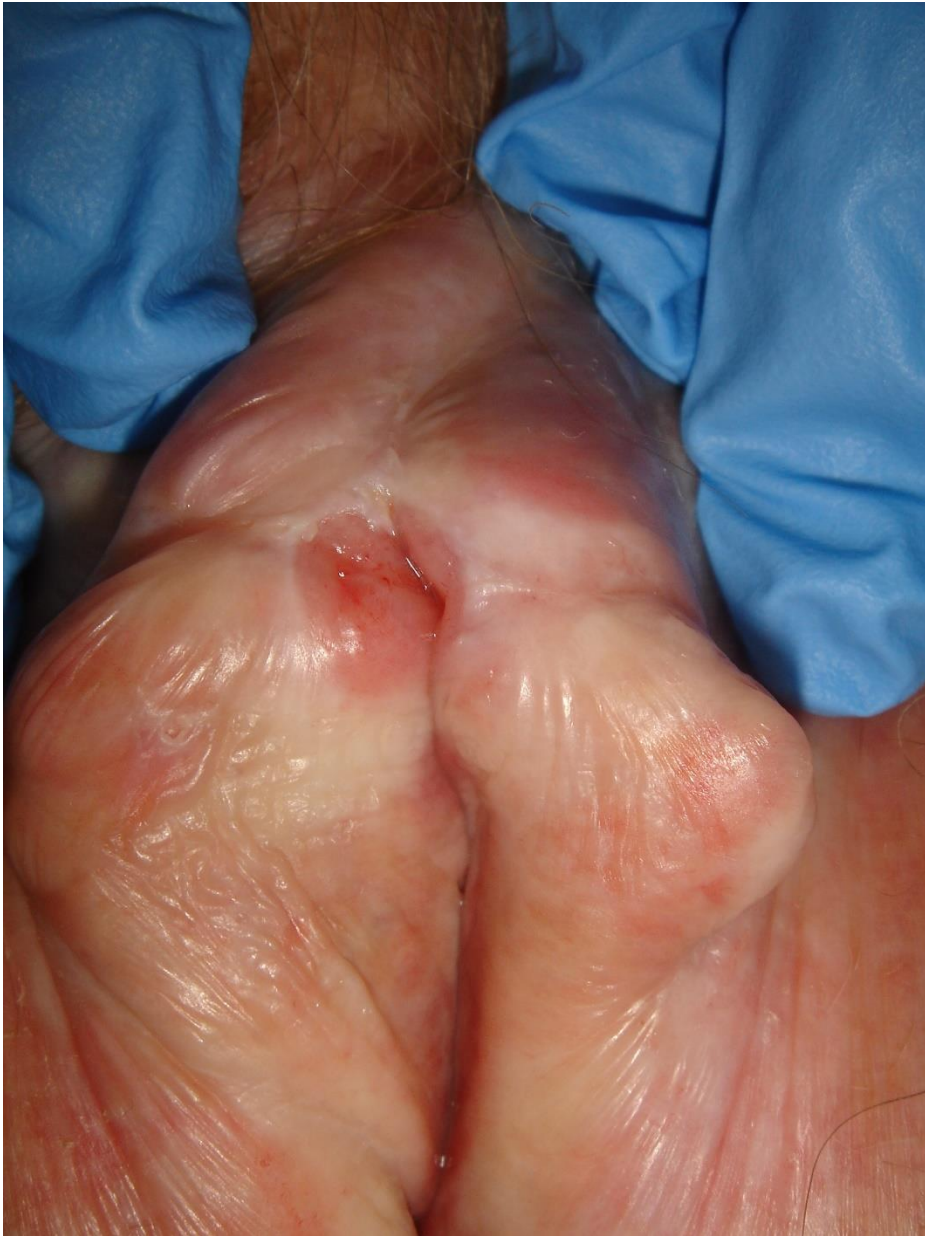

*Image subject to copyright - reprinted with kind permission of the owner*