

## VULVAL CANCER

### VULVAL CANCER AND LICHEN SCLEROSUS

A 2cm well demarcated nodular lesion (cancer) on the left labia with anatomical loss and clitoral hood fusion.



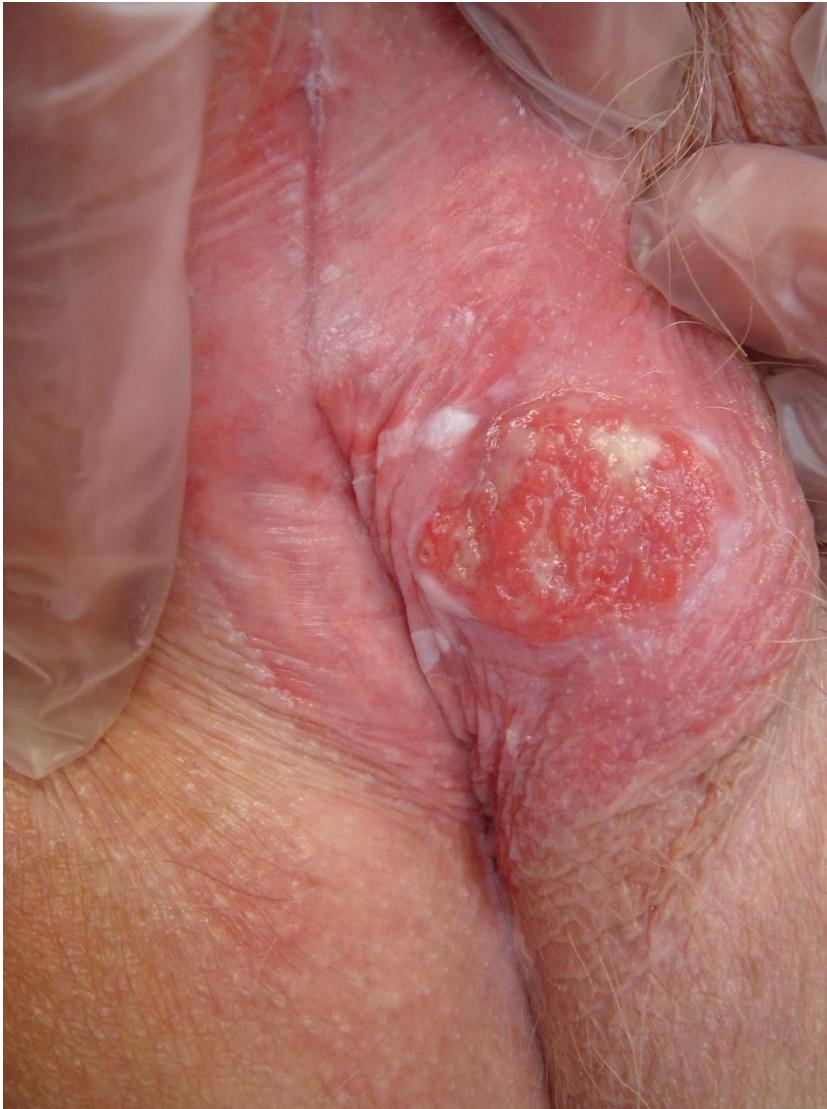

*Image subject to copyright - reprinted with kind permission of the owner*