

VIN - 2

Multifocal hyperkeratotic lesion with reddish patches.



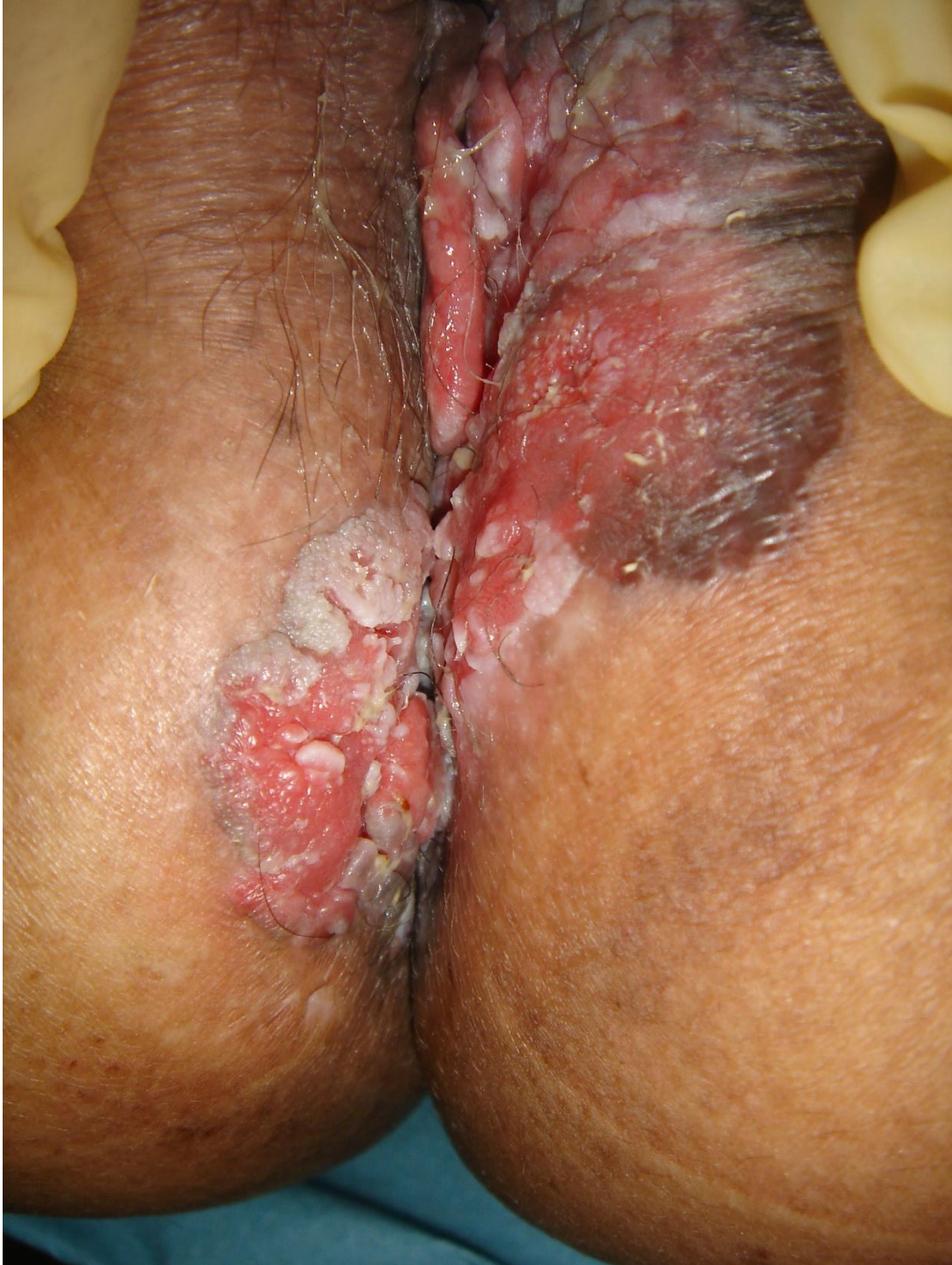

*Image subject to copyright - reprinted with kind permission of the owner*