

## **SEXUALLY TRANSMITTED DISEASE - 2**

### **GENITAL HERPES AND LICHEN SCLEROSUS**

Multiple weeping, shallow based ulcers on a background of skin whitening, pigmentation, and anatomical loss (Lichen Sclerosus).



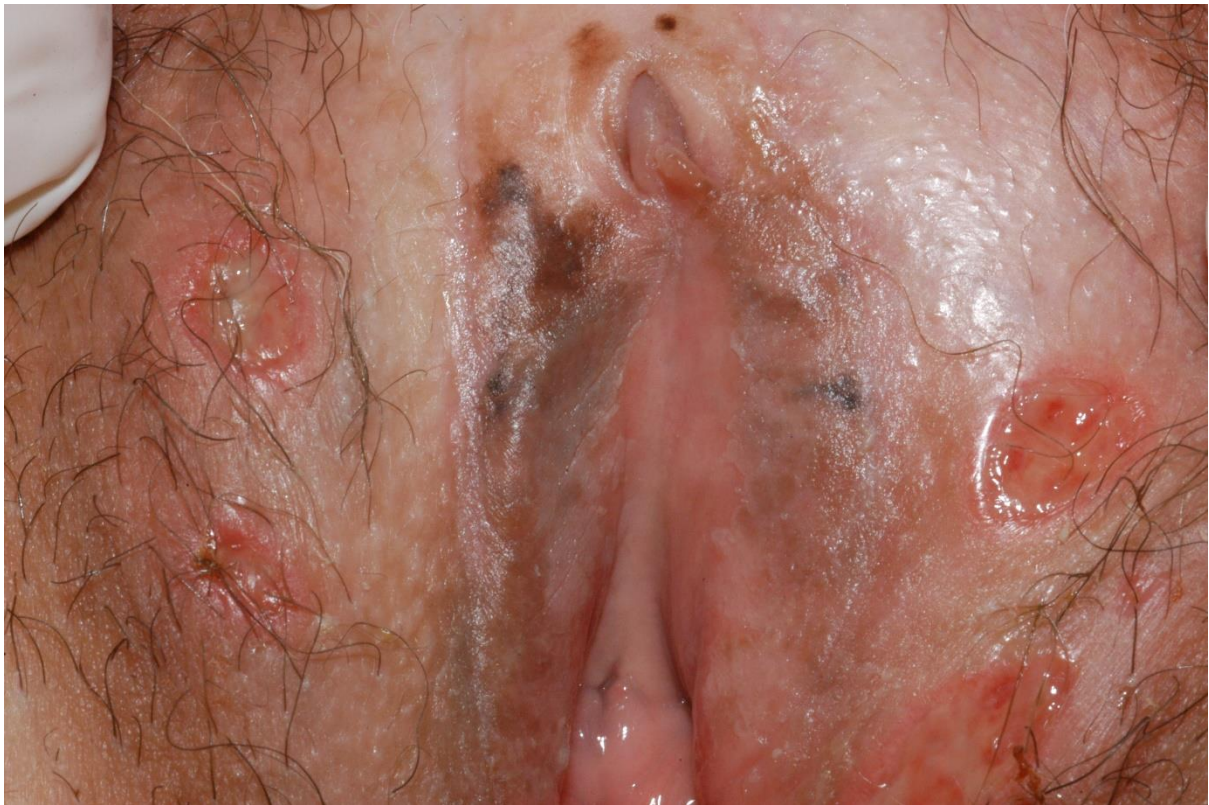

*Image subject to copyright - reprinted with kind permission of the owner*