

PAGET'S DISEASE - 6

Scaly plaque affecting the labia majora with pink patches and hyperkeratosis.
The redness is less prominent in pigmented skin.



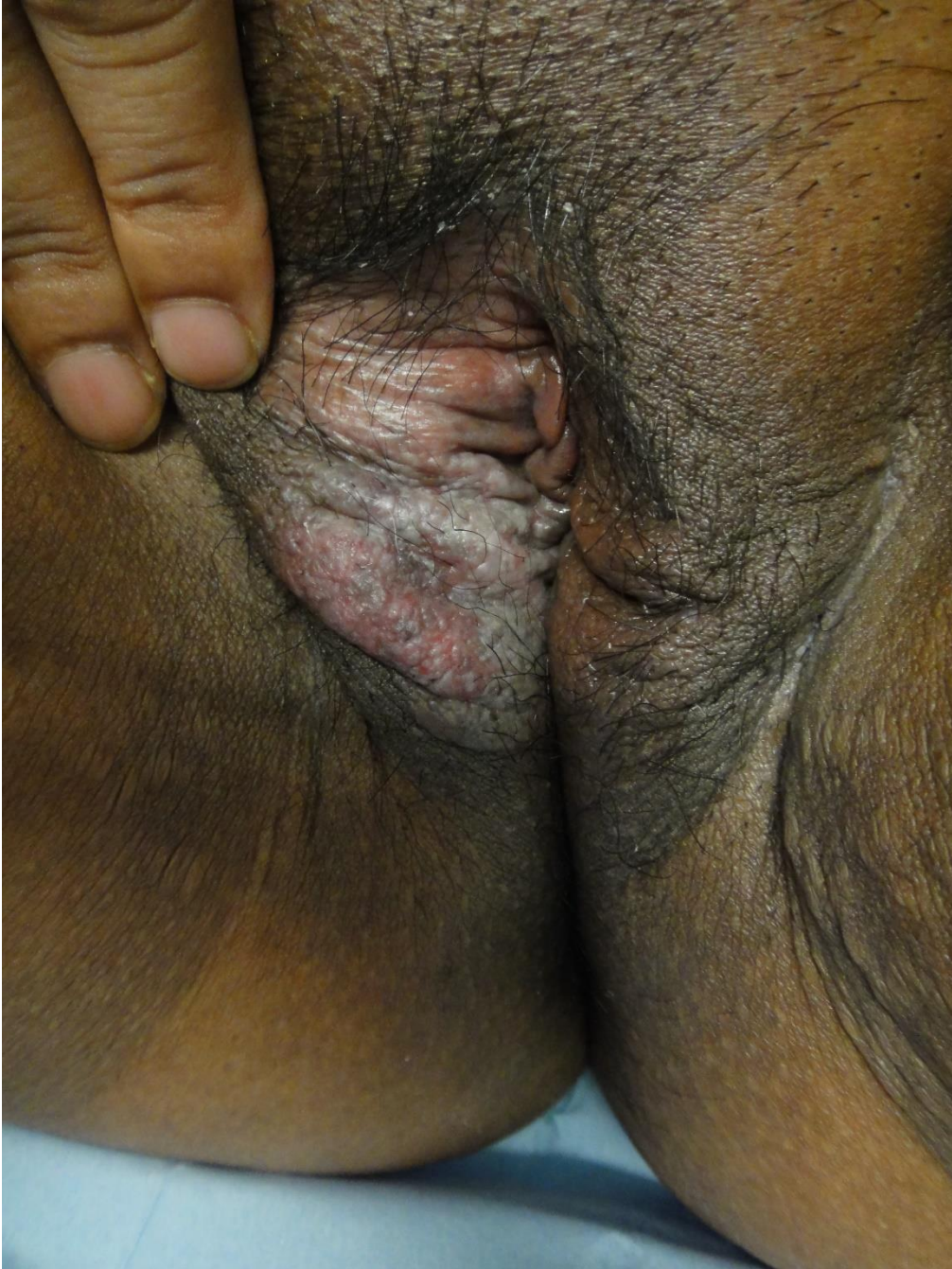

Image subject to copyright - reprinted with kind permission of the owner