

PAGET'S DISEASE - 5

Extramammary Paget Disease with reddened patches affecting the perineum and peri-anal area before and after topic imiquimod.



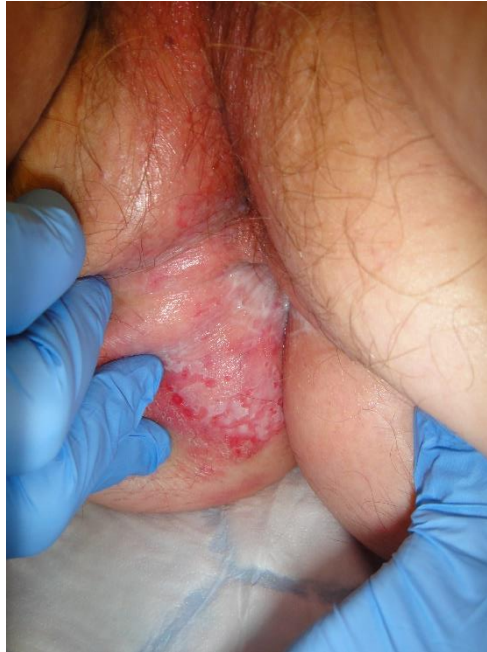

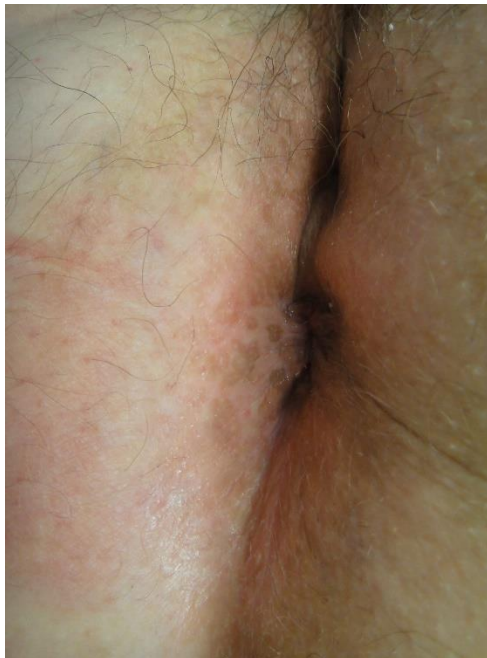

Image subject to copyright - reprinted with kind permission of the owner