

PAGET'S DISEASE - 4

Red scaly plaque with hyperkeratosis affecting the labia majora and perianal areas.



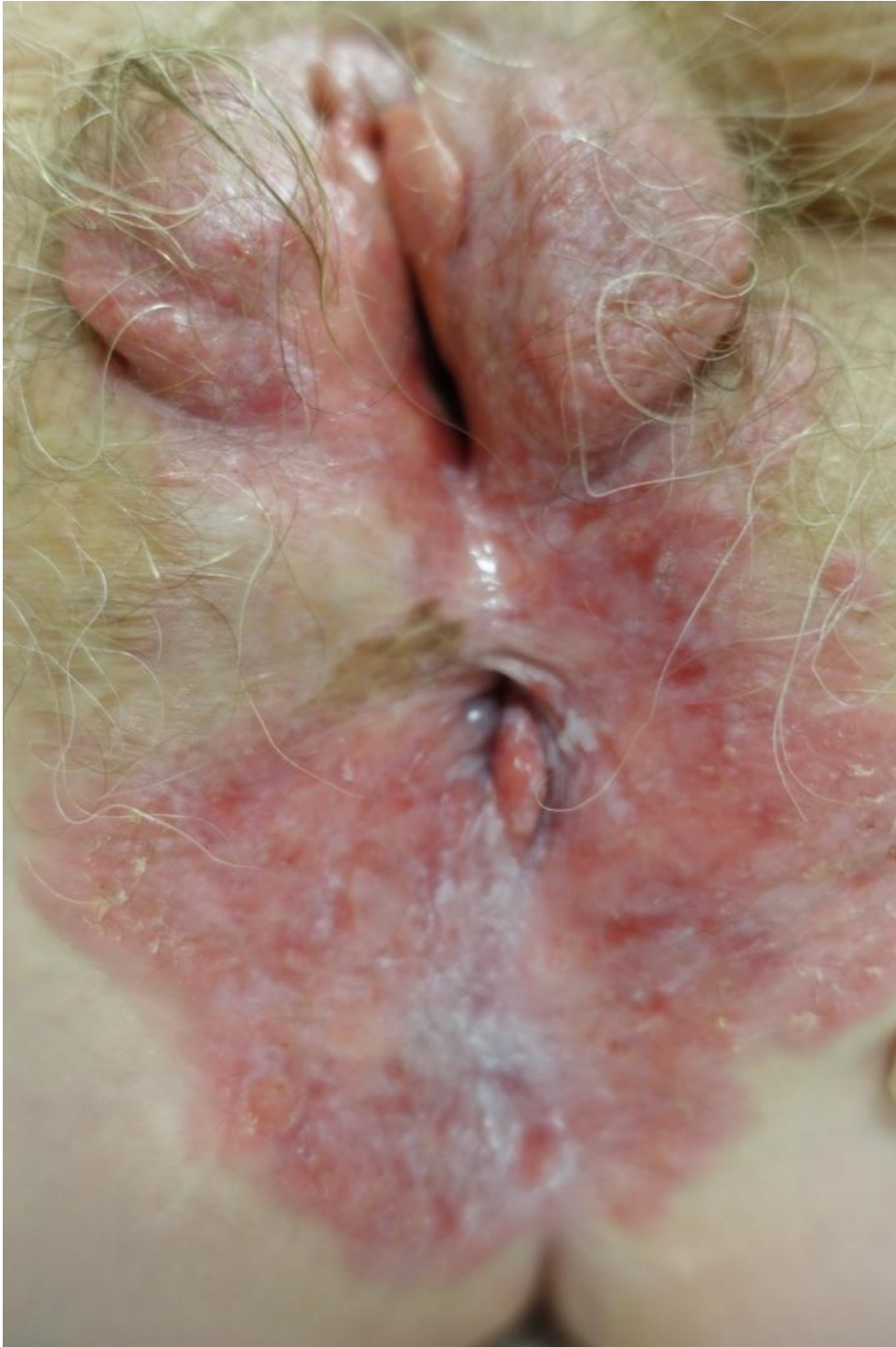

Image subject to copyright - reprinted with kind permission of the owner