

PAGET'S DISEASE - 3

Post-surgical appearance following total vulvectomy and radiotherapy. Persistent red scaly plaque with islands of hyperkeratosis.



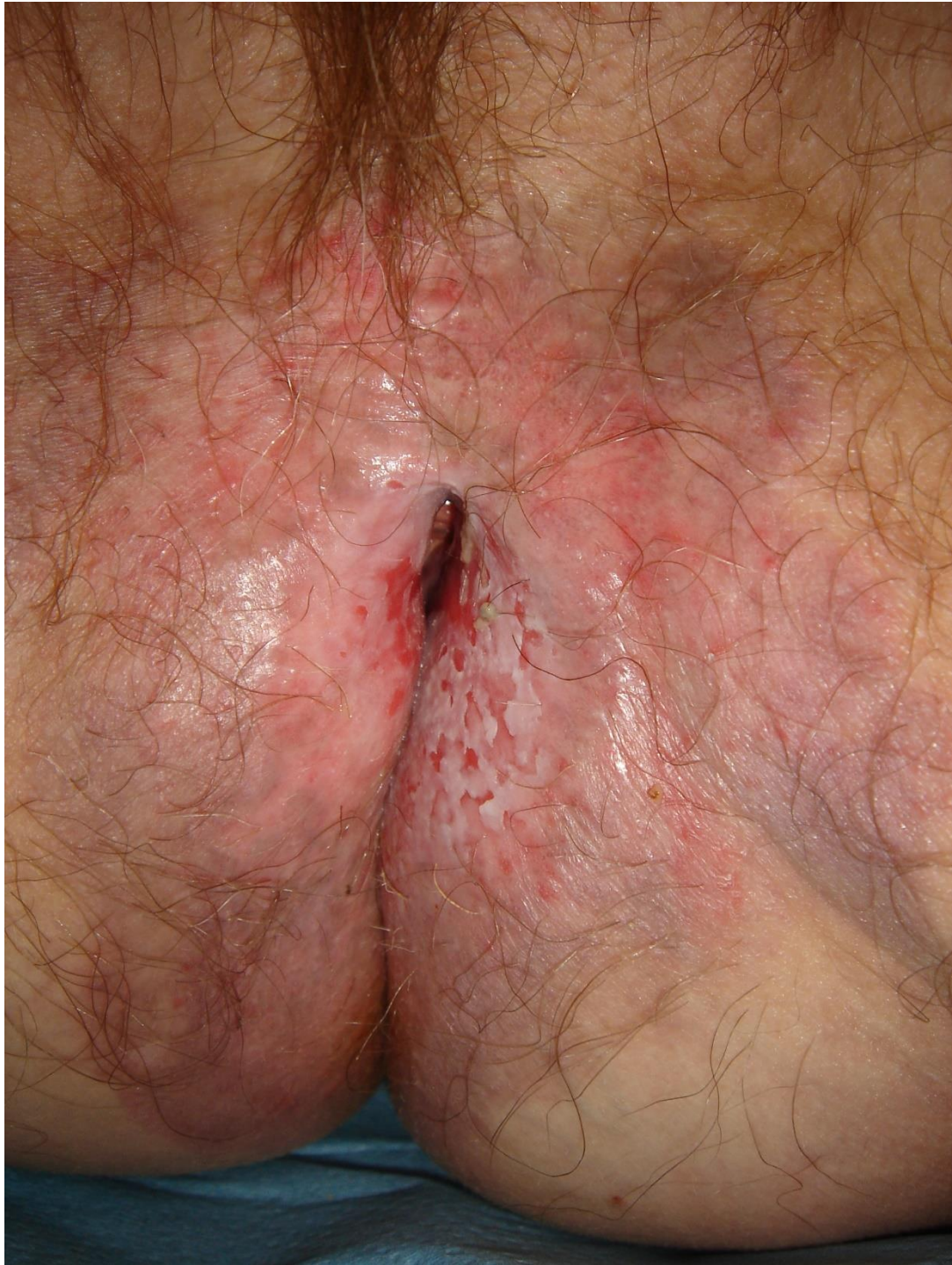

Image subject to copyright - reprinted with kind permission of the owner