

PAGET'S DISEASE - 2

Well-demarcated red, scaly plaque on the vulva and perineum with irregular margins, weepy erosions with maceration. Biopsy may be required to exclude invasion.



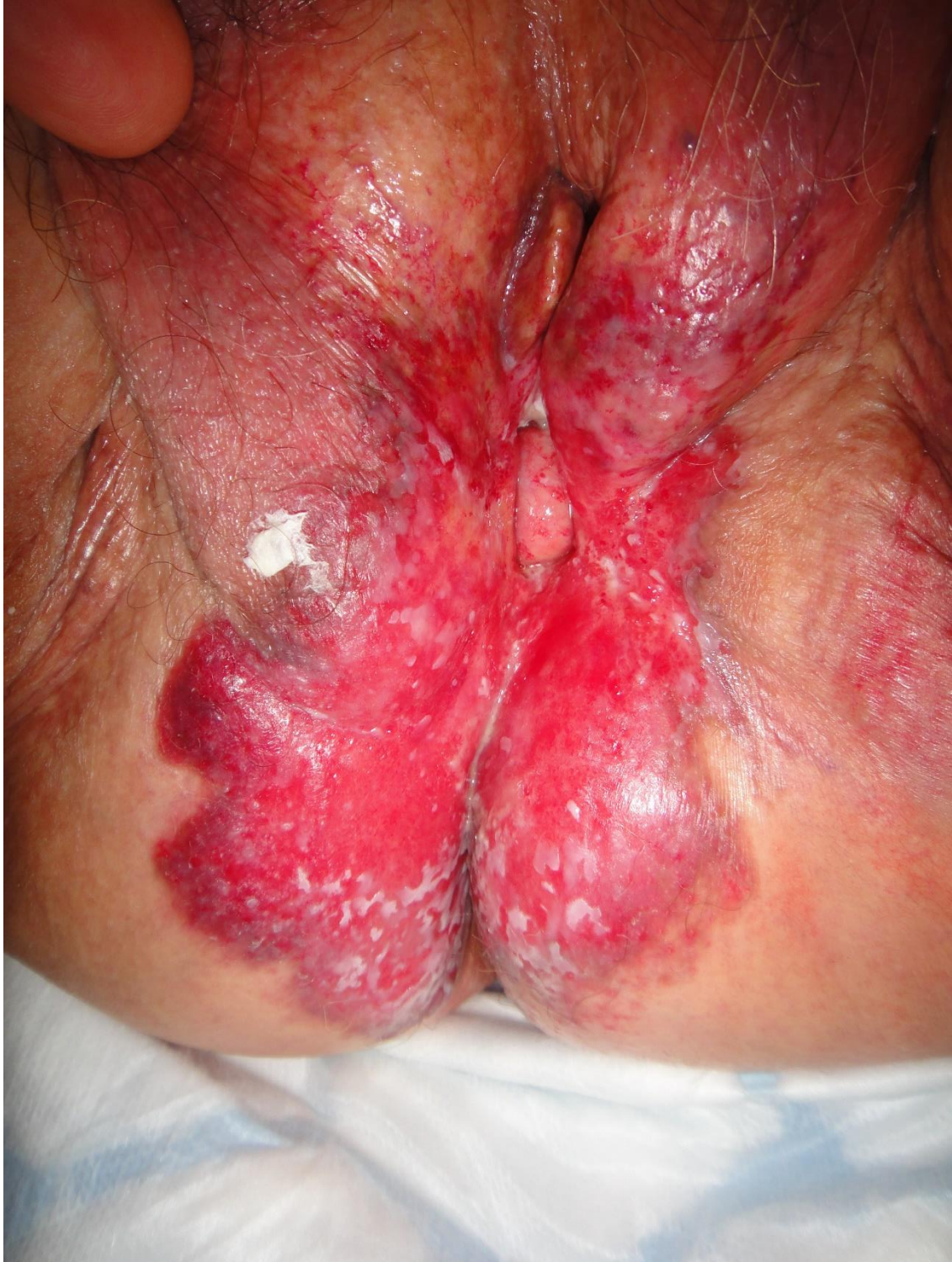

Image subject to copyright - reprinted with kind permission of the owner