NORMAL ANATOMY

SEBACEOUS GLANDS (FORDYCE SPOTS)

Multiple small smooth yellow papules on the inner right labial minora. These are visible sebaceous glands and a normal anatomical feature of the vulva.

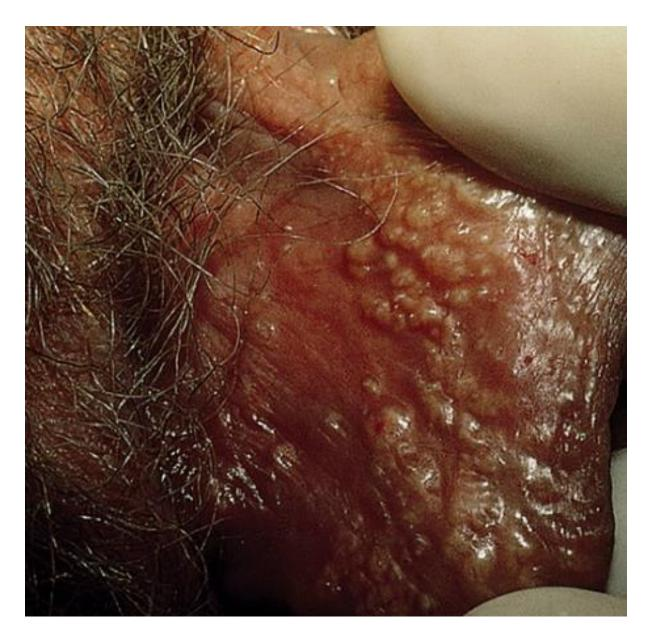

Image subject to copyright - reprinted with kind permission of the owner