

NORMAL ANATOMY

NORMAL VULVA (CLITORIS & HOOD)

The clitoral hood (prepuce) is pulled back to show the body of the clitoris.



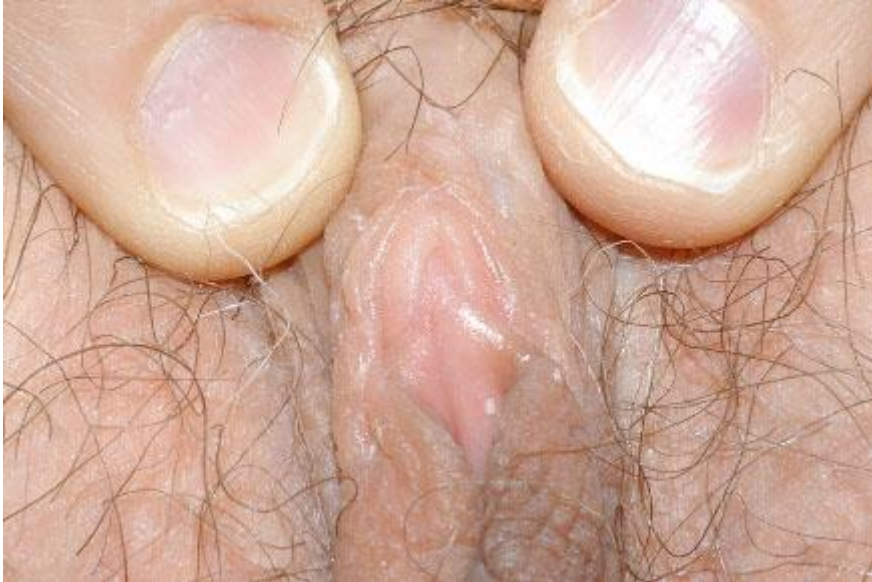

Image subject to copyright - reprinted with kind permission of the owner