

NORMAL ANATOMY

NORMAL ADULT VULVA 2

A normal vulva. The pigmented labia minora are separated to show the vestibule (pink) and the entrance to the vagina.

The fourchette is at the bottom of the picture (at the back of the entrance to the vagina).

The clitoris not seen in this photo.

Please note there is a wide variation in normal appearances of the vulva.



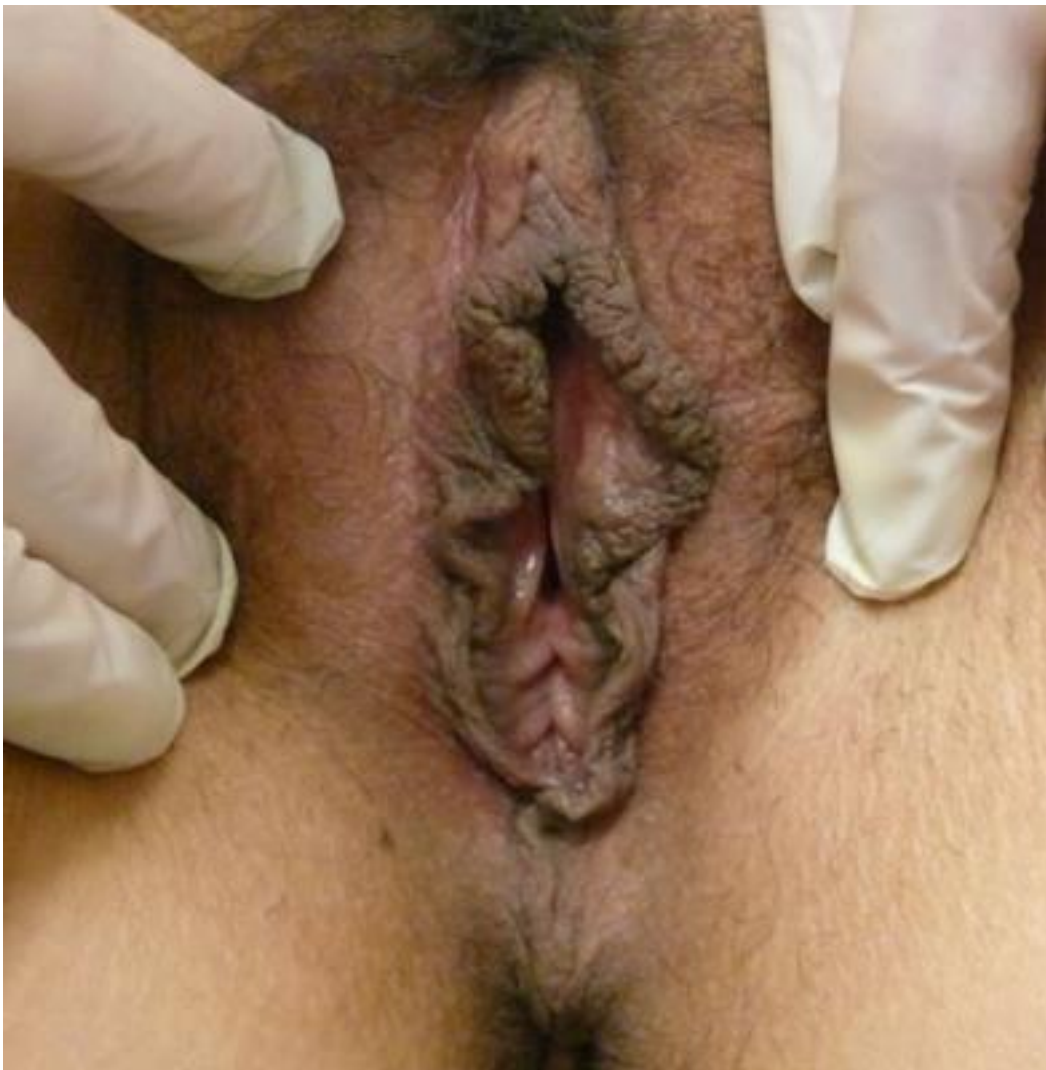

Image subject to copyright - reprinted with kind permission of the owner