

## MISCELLANEOUS - 4

### SEBORRHOEIC KERATOSES

A well circumscribed, perineal, pigmented plaque.  
A benign common skin condition confirmed by biopsy.



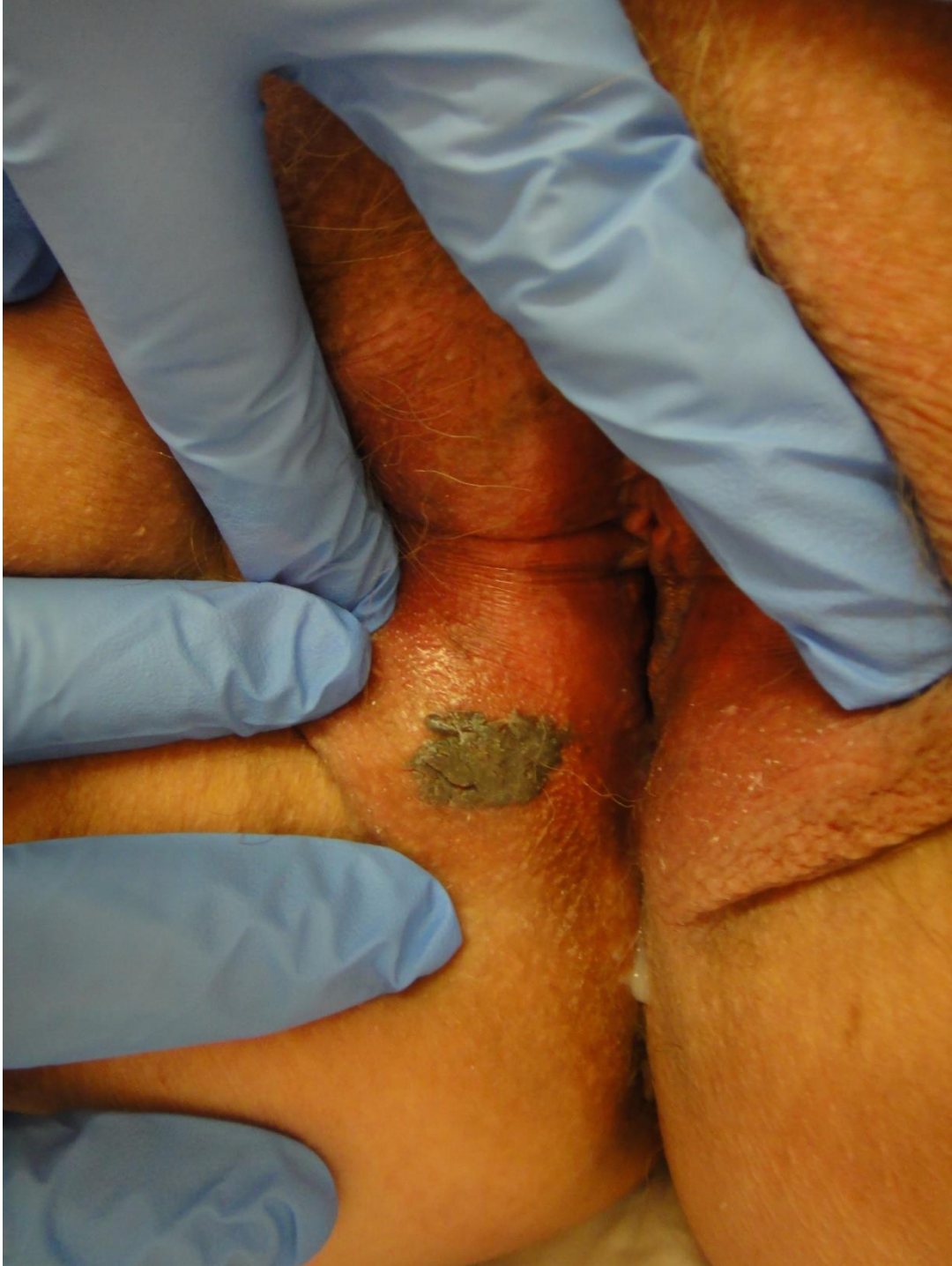

*Image subject to copyright - reprinted with kind permission of the owner*