

**MISCELLANEOUS - 2**

**BENIGN MELANOSIS**

Widespread pigmentation of the labia majora and minora.



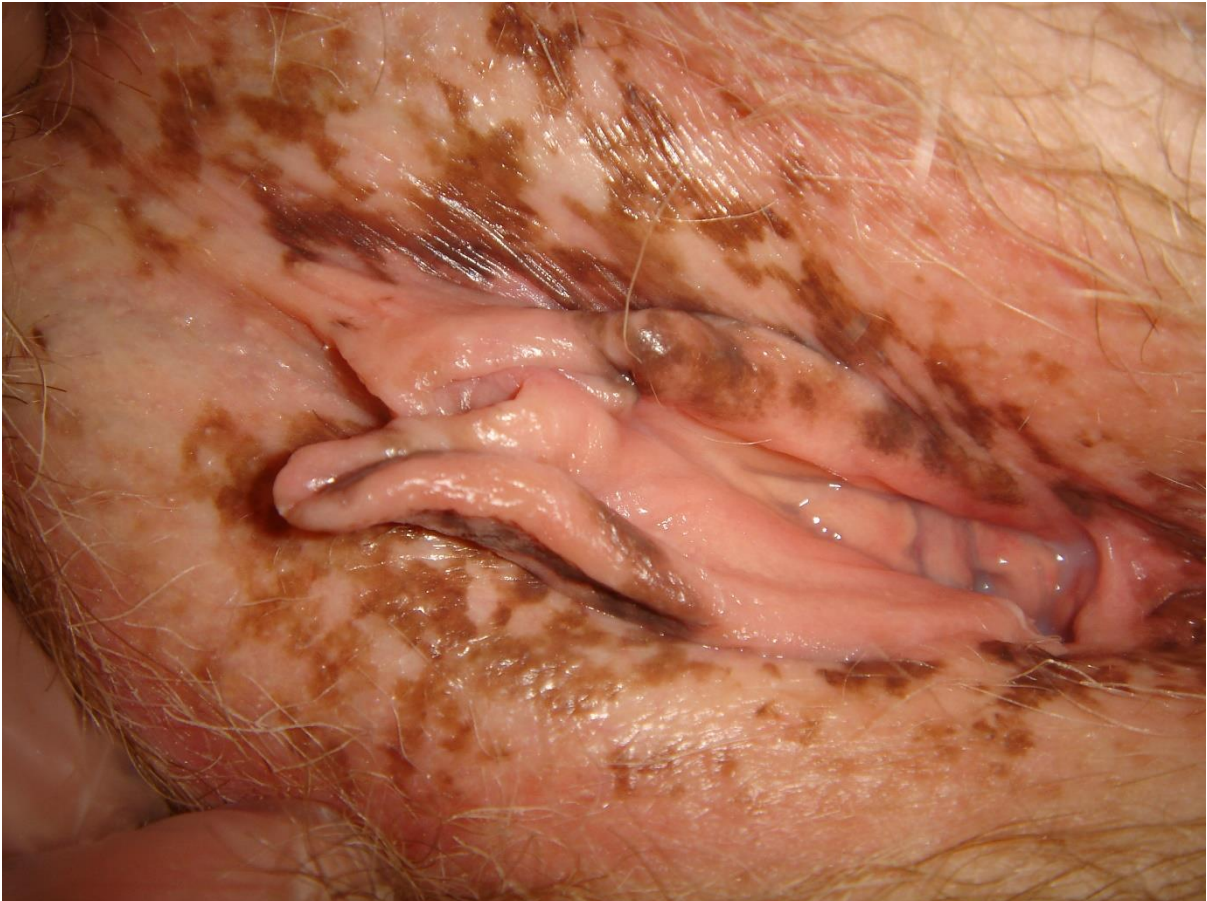

*Image subject to copyright - reprinted with kind permission of the owner*