

MISCELLANEOUS - 1

APTHOUS ULCER OF THE VULVA VESTIBULE

Isolated, well defined ulceration with exudate.



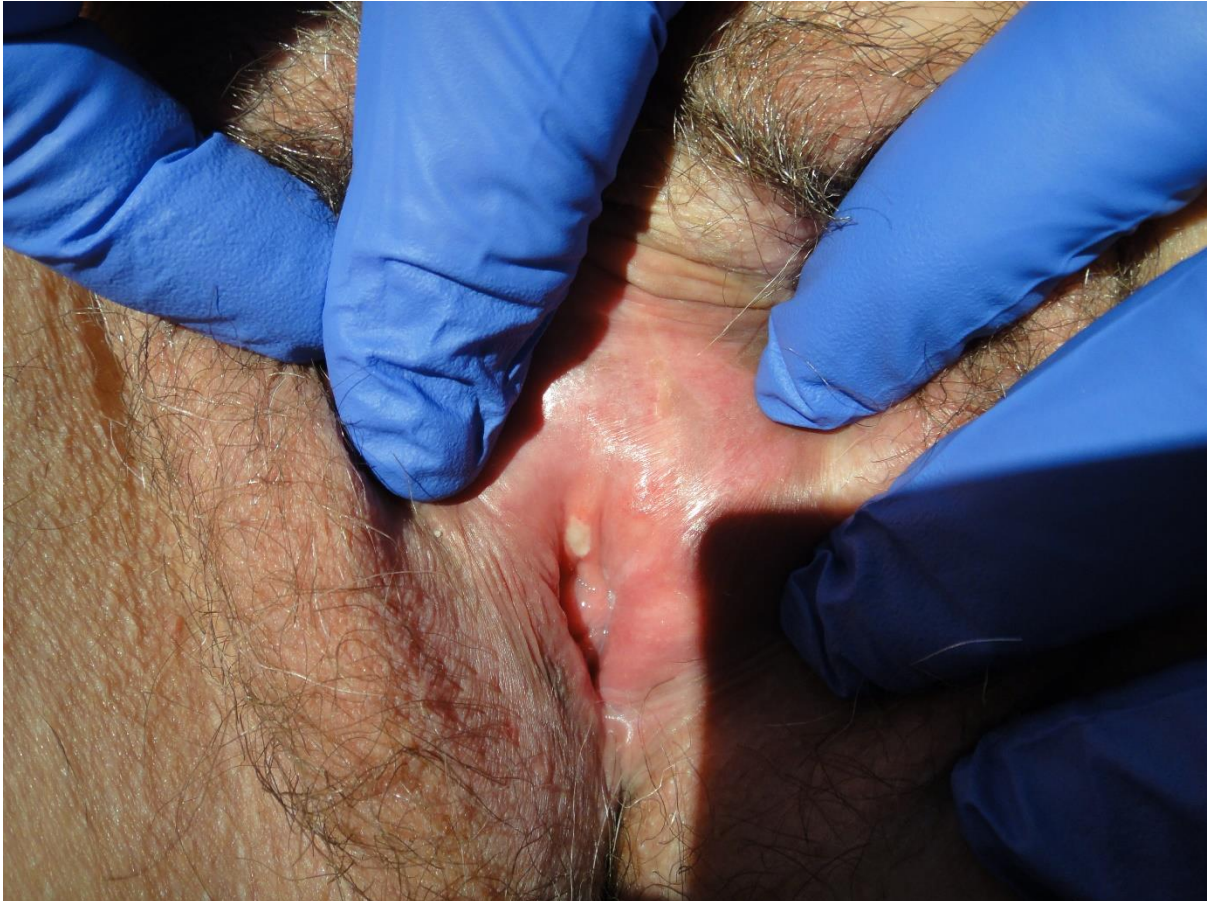

Image subject to copyright - reprinted with kind permission of the owner