

LICHEN SCLEROSUS 9

LICHEN SCLEROSUS WITH MAJOR VULVAL DESTRUCTION

Clitoris exposed by retraction of clitoral hood. Widespread pallor. Resorbed labia minora and flattened interlabial sulci. Increased pigmentation around introitus. Loss of elasticity.



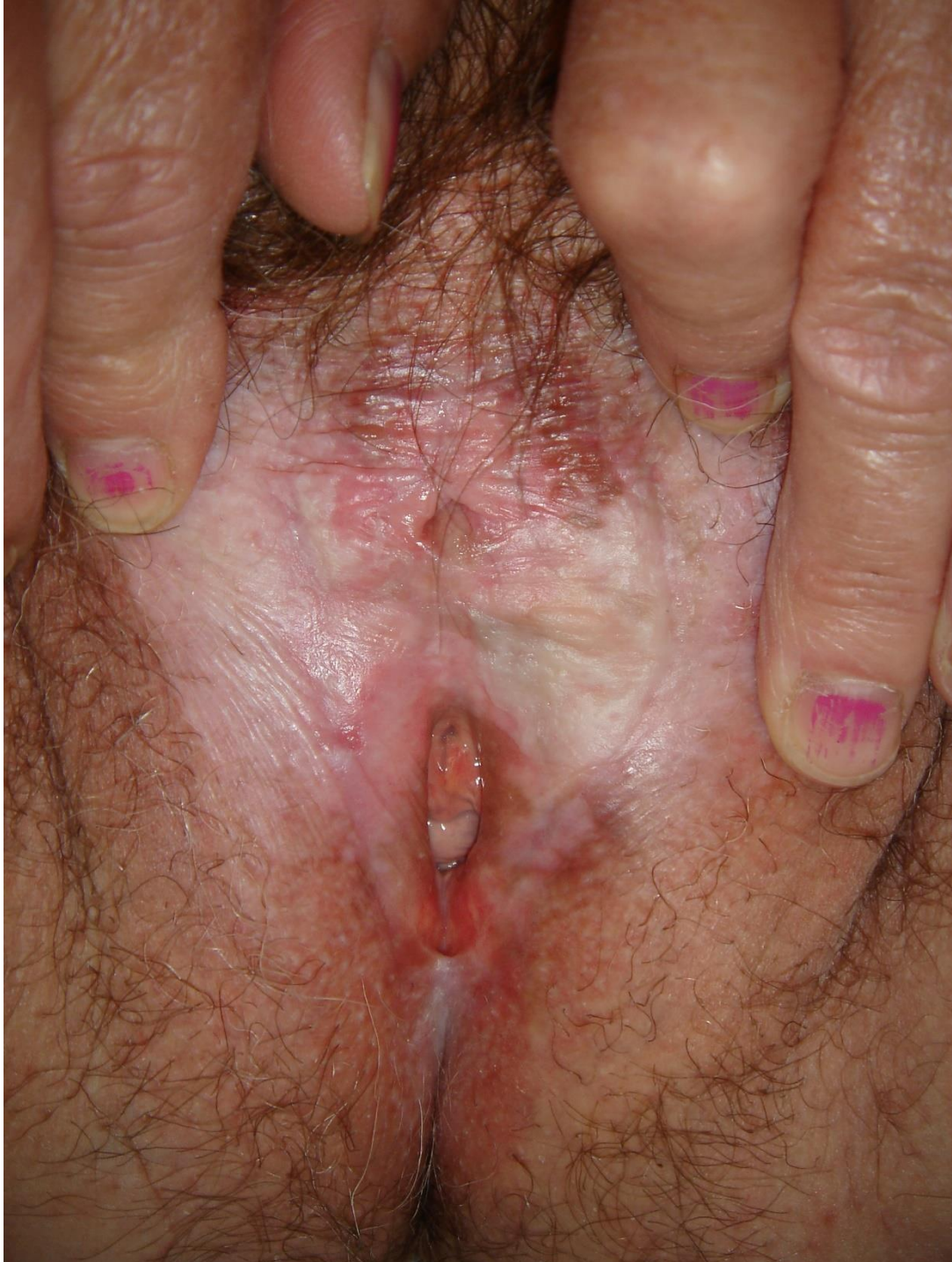

Image subject to copyright - reprinted with kind permission of the owner