

LICHEN SCLEROSUS 8

LICHEN SCLEROSUS WITH ULCERATION

Thickened swollen clitoral hood. Obscured clitoris. Intense pallor on left labium minus with associated patch of pigmentation. Pallor and scarring extending to perineum and inner buttocks. Multiple ulcers including posterior fourchette.



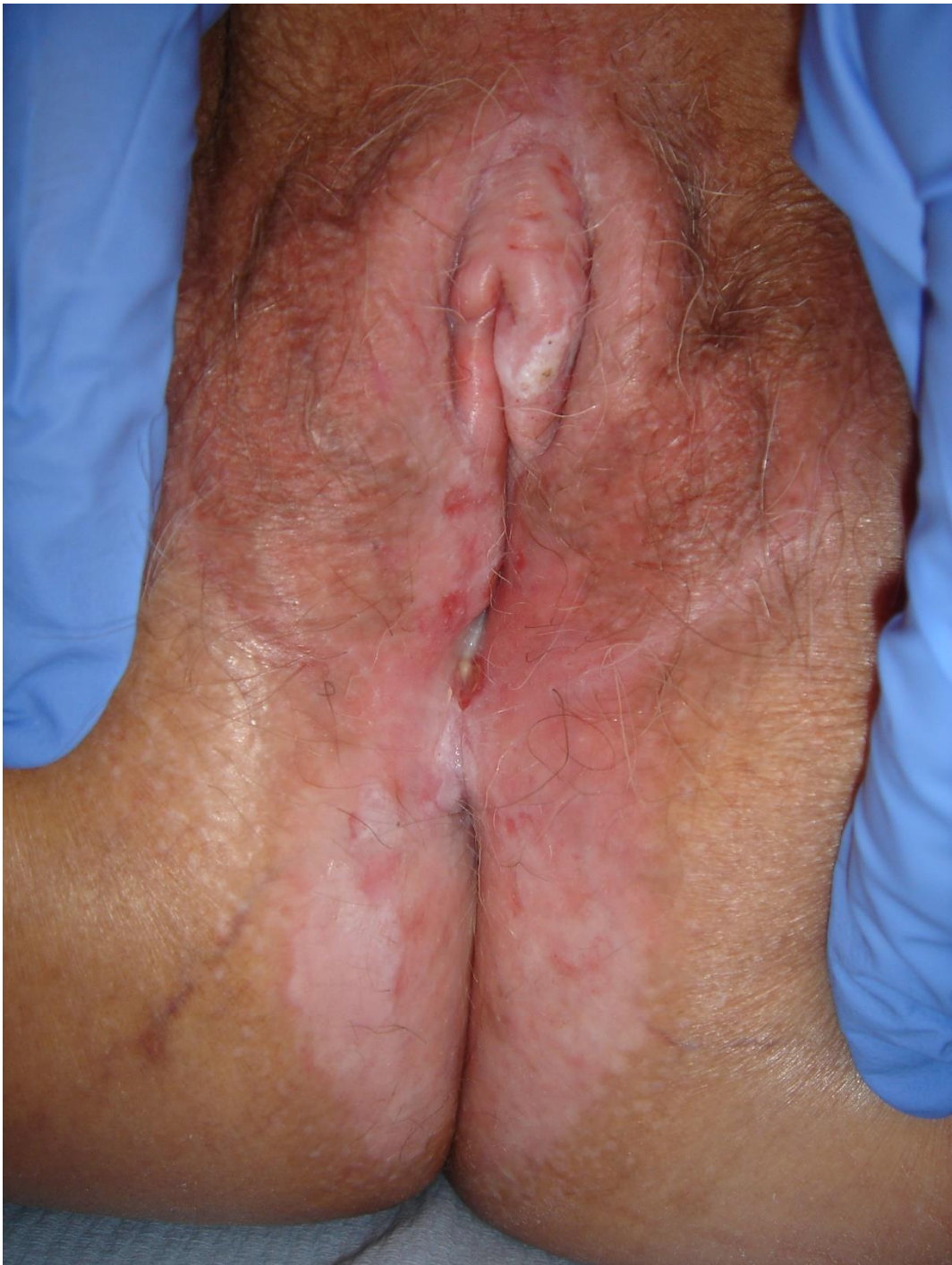

Image subject to copyright - reprinted with kind permission of the owner