

LICHEN SCLEROSUS 7

LICHEN SCLEROSUS ON PIGMENTED SKIN

Pallor on vulva extending onto perineum. Loss of labia minora. Obscured clitoris, thickened white hood. Increased pigmentation around introitus.



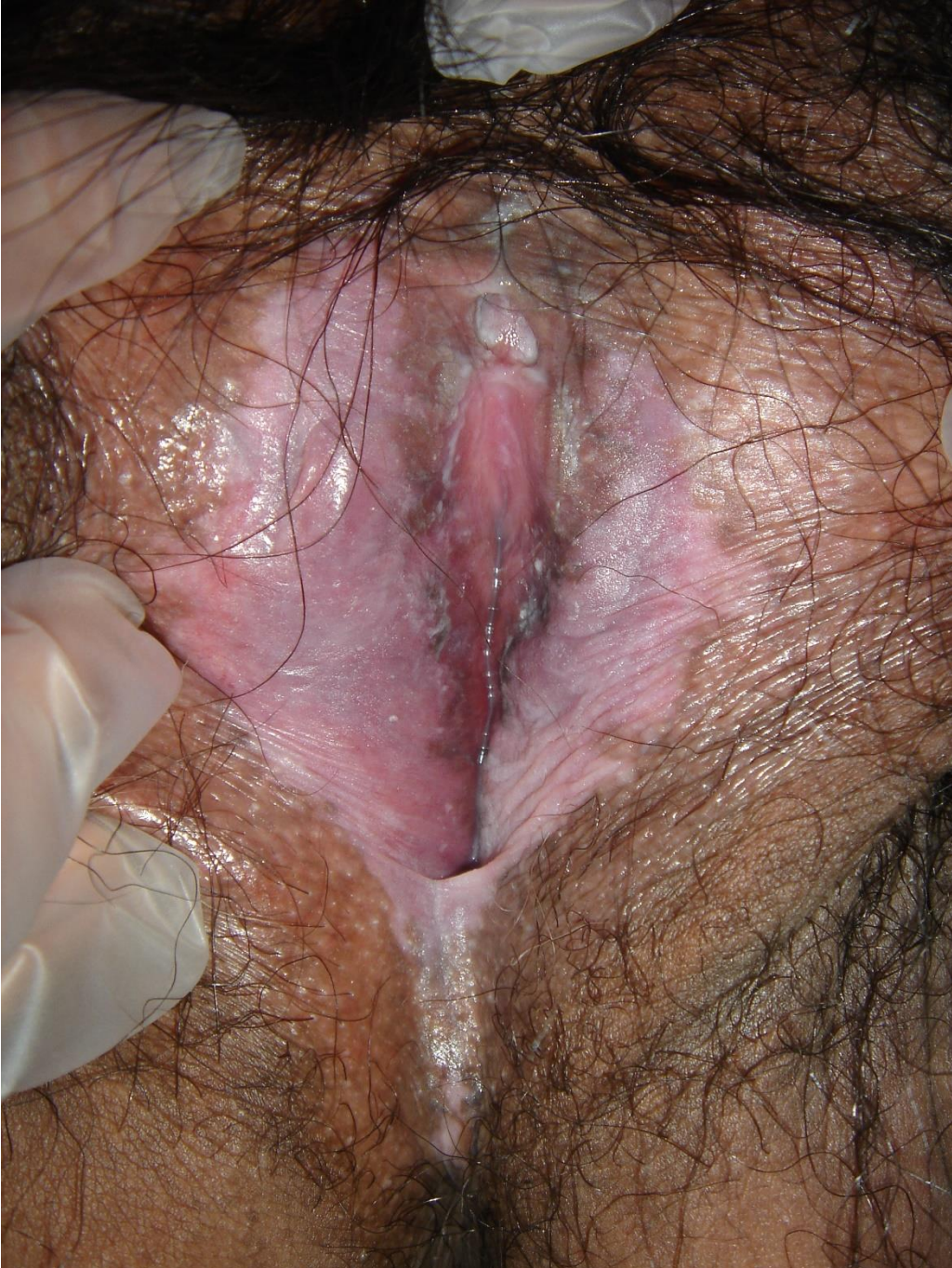

Image subject to copyright - reprinted with kind permission of the owner