

LICHEN SCLEROSUS 6

SCARRED VULVAL LICHEN SCLEROSUS

Resorbed labia minora. Fusion across interlabial sulci. Obscured clitoris with fusion and thickening of hood. Pallor and areas of pigmentation. Scarring and one abrasion on left side. Reduced introitus.



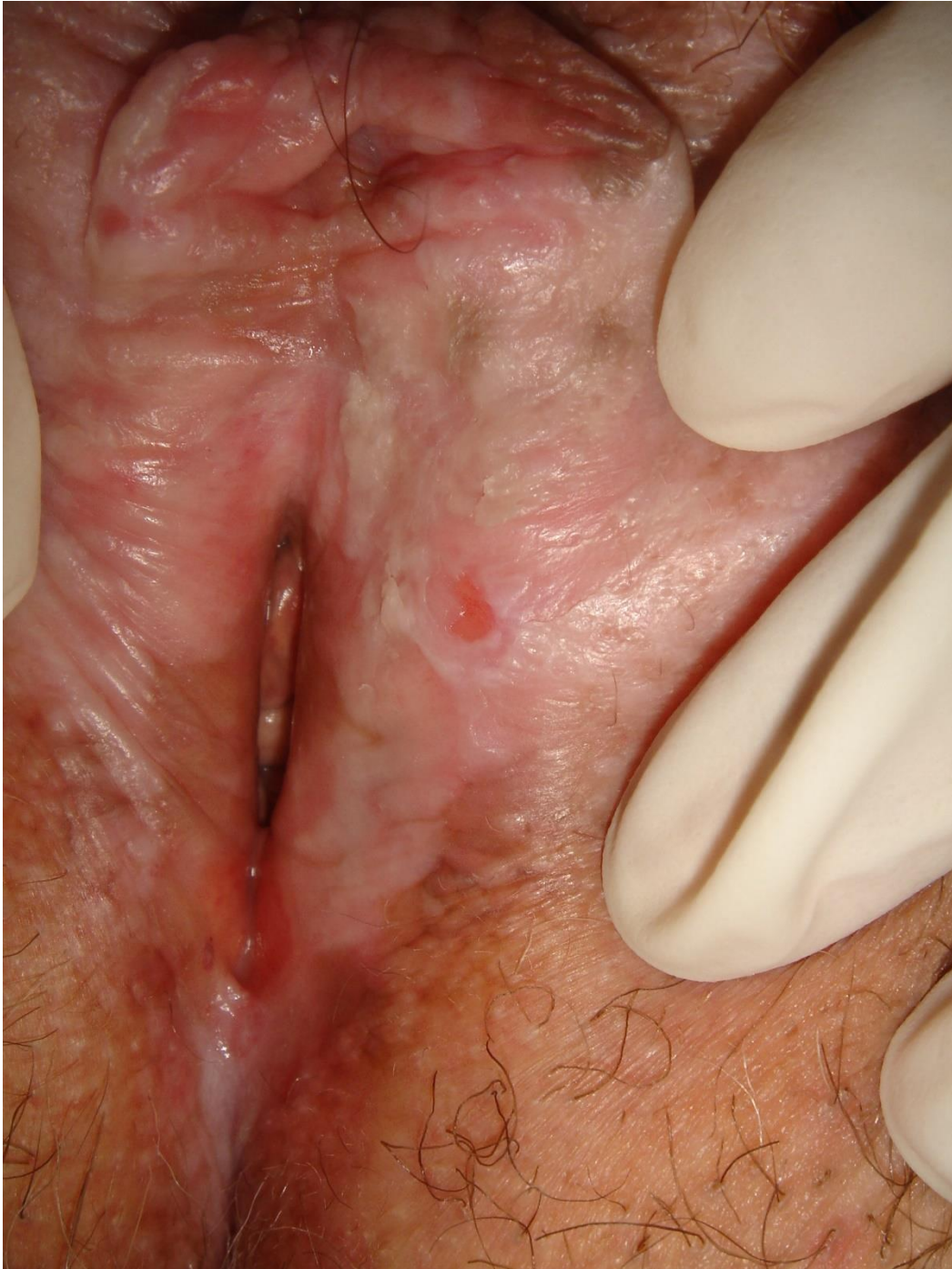

Image subject to copyright - reprinted with kind permission of the owner