

LICHEN SCLEROSUS 5

VULVAL LICHEN SCLEROSUS

Pallor both labia minora. Obscured clitoris. Thickened clitoral hood.
Loss of labial structures. Flattened interlabial sulci.



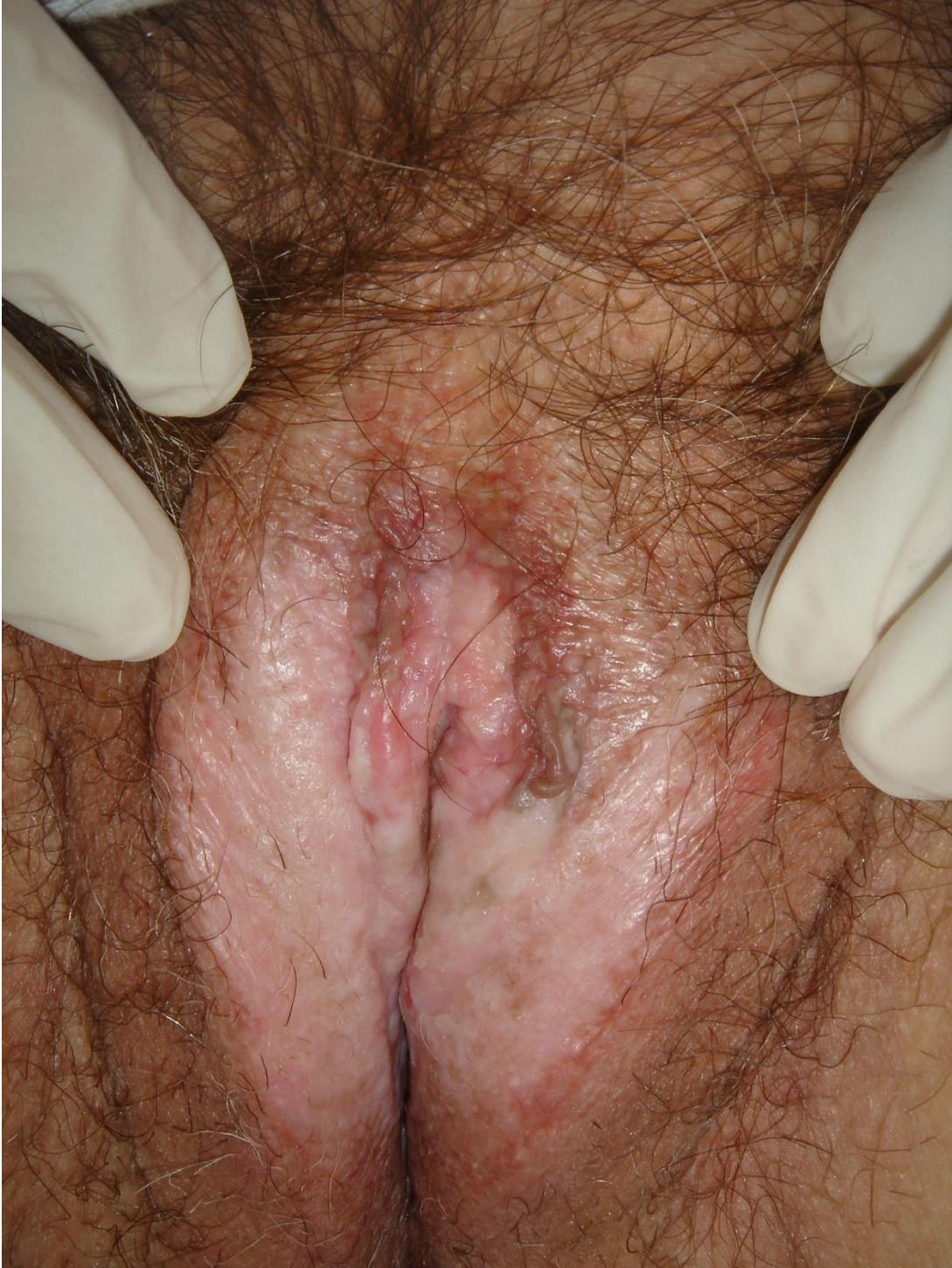

Image subject to copyright - reprinted with kind permission of the owner