

LICHEN SCLEROSUS 4

PERICLITORAL LICHEN SCLEROSUS

Pallor both sides anterior labia. Fusion anterior interlabial folds. Ulceration under clitoris.



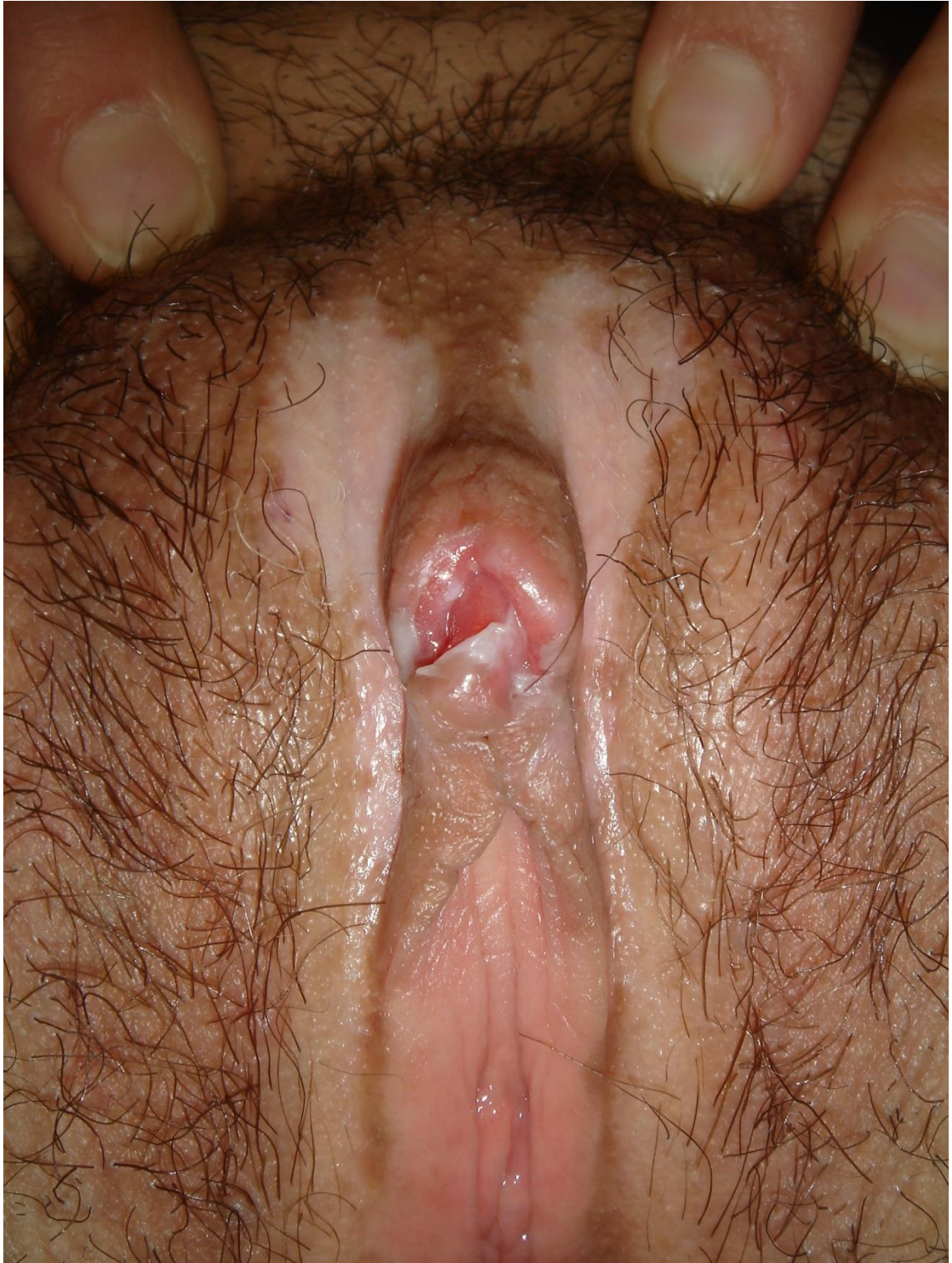

Image subject to copyright - reprinted with kind permission of the owner