

LICHEN SCLEROSUS 3

LICHEN SCLEROSUS CLITORAL HOOD

Fusion right lower clitoris. Thickened scarred pallor under hood.



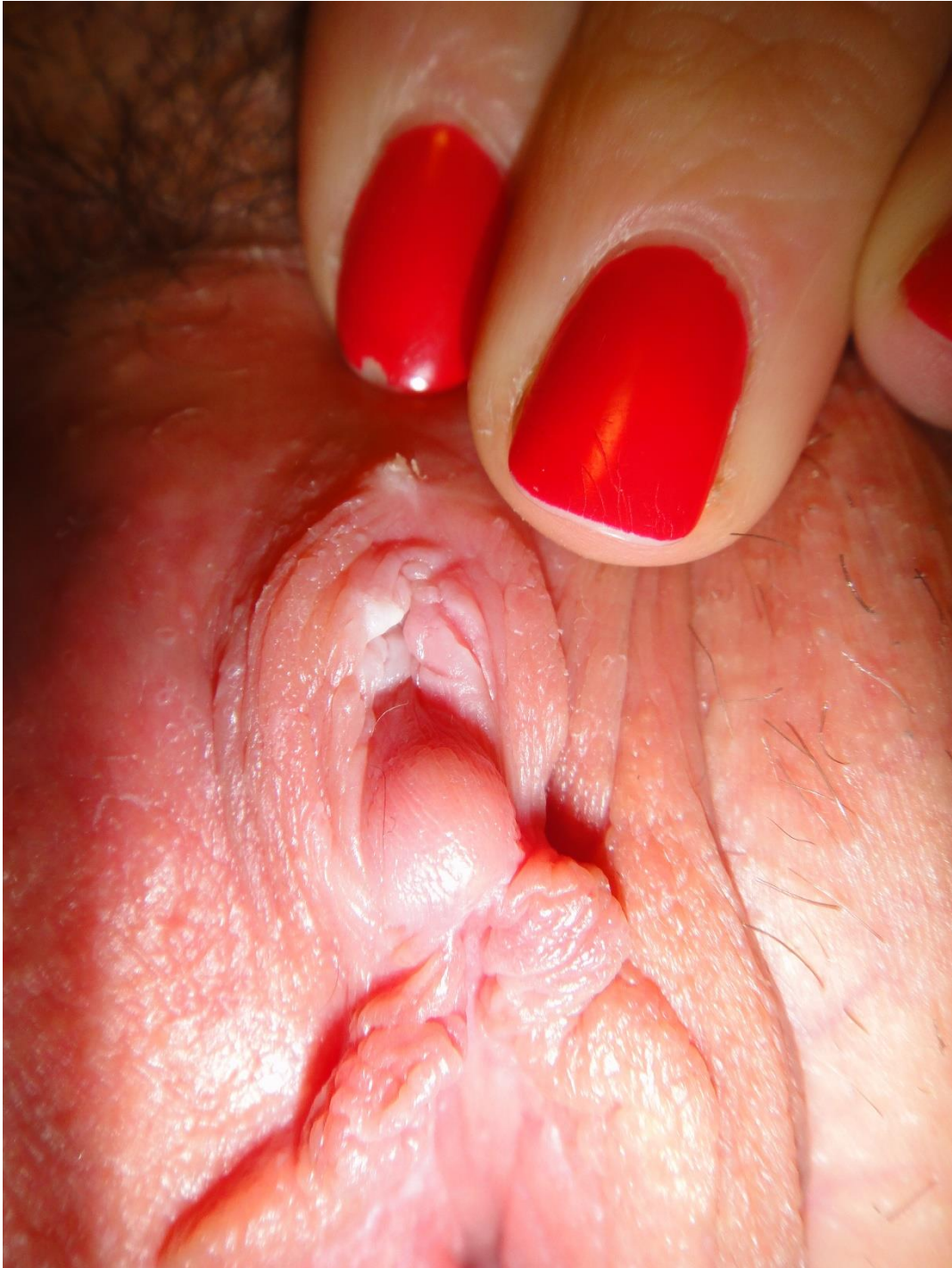

Image subject to copyright - reprinted with kind permission of the owner