

LICHEN SCLEROSUS 2

LICHEN SCLEROSUS ANTERIOR VULVA

Pale clitoris. Fusion over hood with slight pallor.



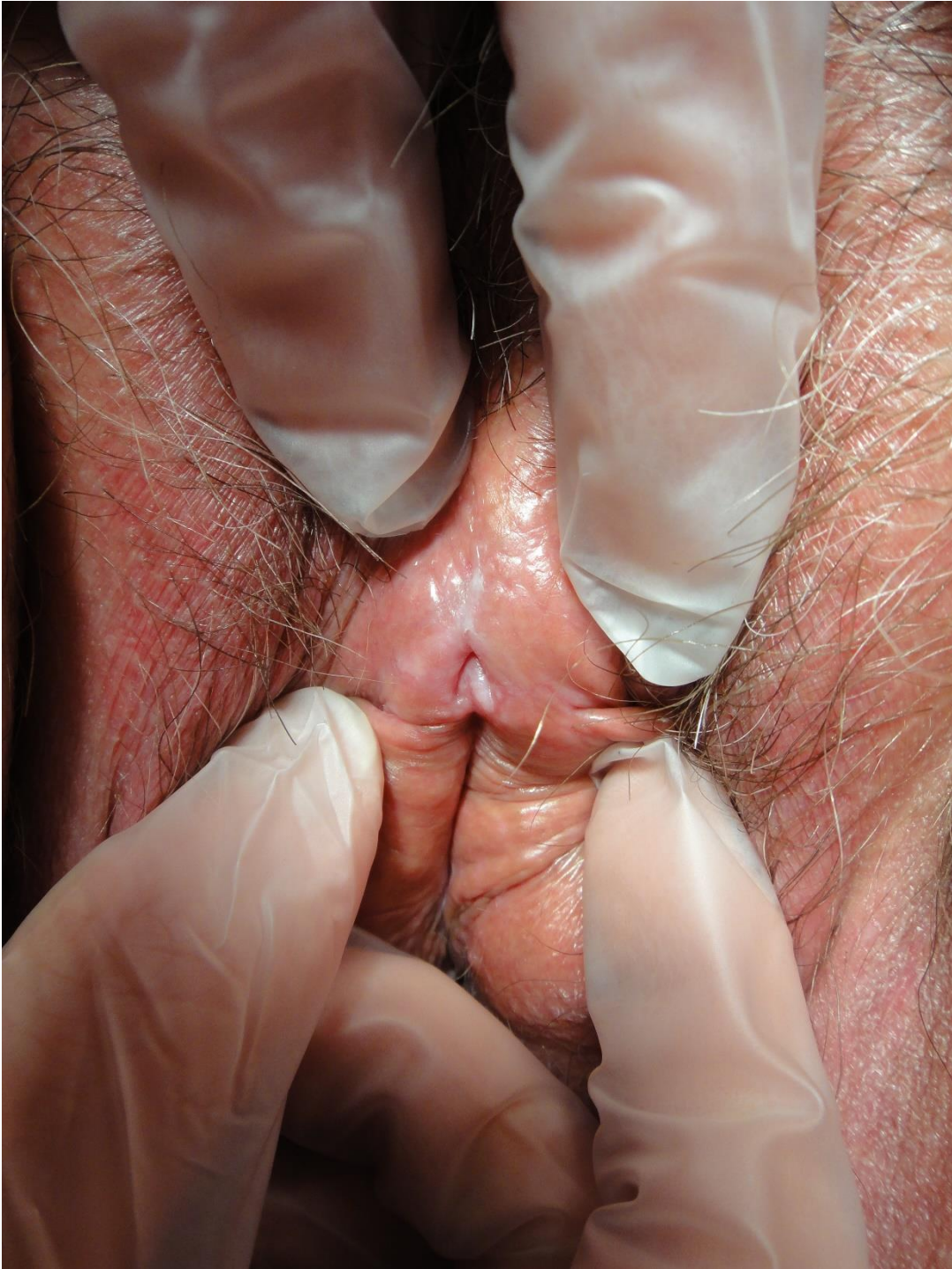

Image subject to copyright - reprinted with kind permission of the owner