

LICHEN SCLEROSUS 13

INTROITAL STENOSIS IN LICHEN SCLEROSUS

Loss of vulval structures with fusion.
Introitus fused.



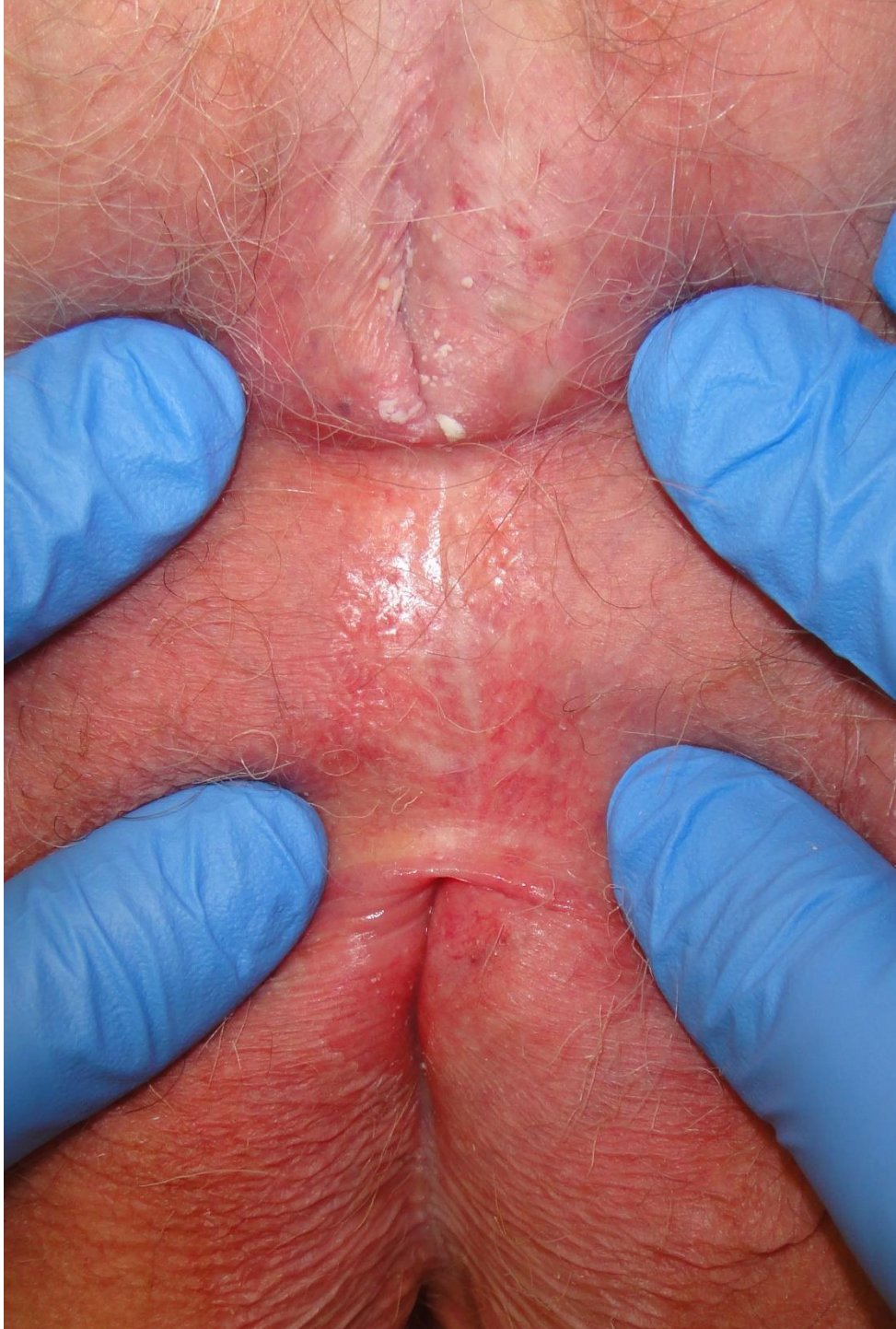

Image subject to copyright - reprinted with kind permission of the owner