

LICHEN SCLEROSUS 12

LICHEN SCLEROSUS IN PIGMENTED SKIN

Loss of vulval structures. Reduced introitus.



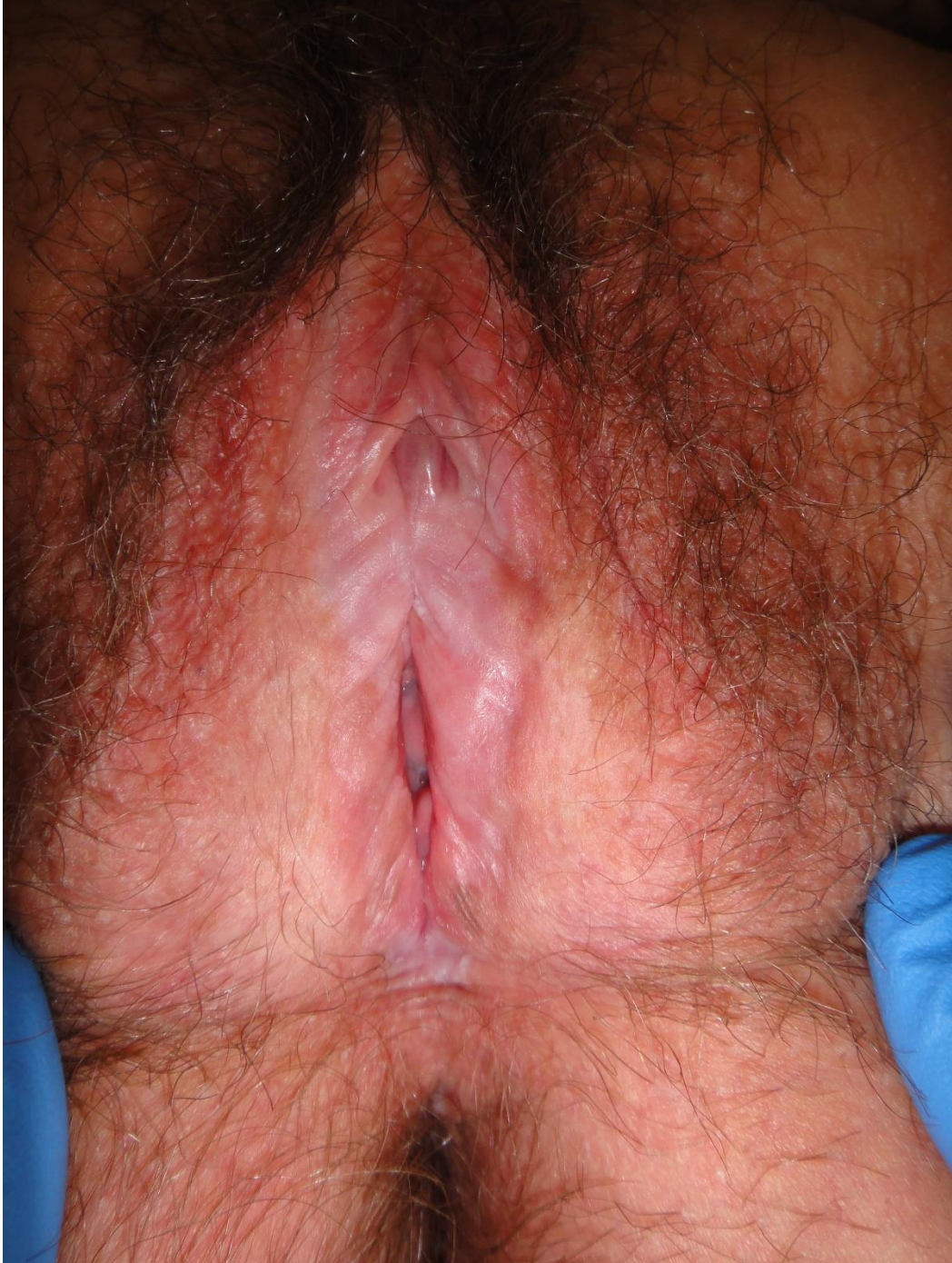

Image subject to copyright - reprinted with kind permission of the owner