

LICHEN SCLEROSUS 11

WIDESPREAD ECCHYMOSES IN LICHEN SCLEROSUS

Labia minora conserved. Multiple ecchymoses on labia minora and labia majora.
Swollen red right labum minus.



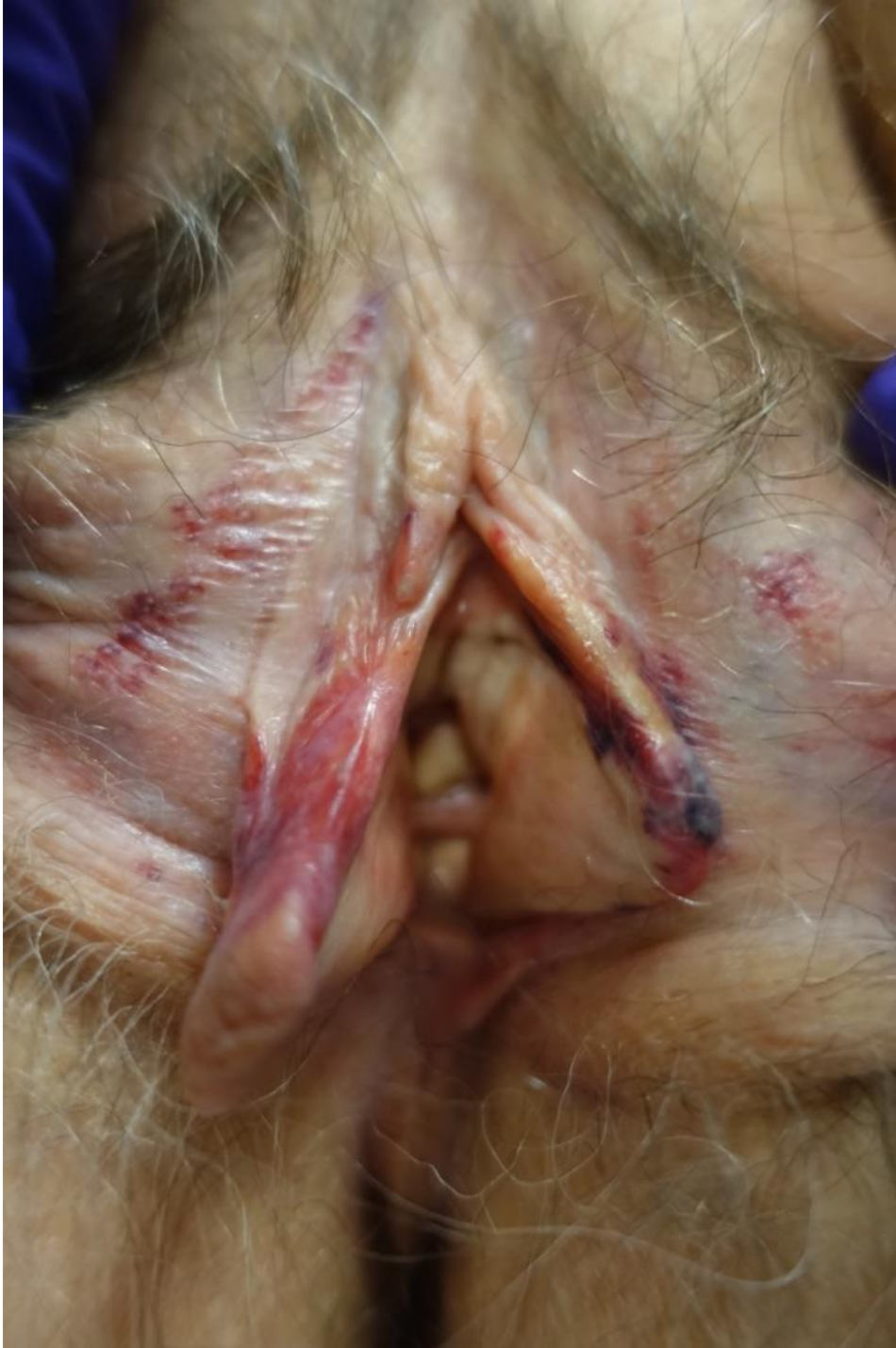

Image subject to copyright - reprinted with kind permission of the owner