

## LICHEN SCLEROSUS 10

### INCREASED PIGMENTATION AND RAISED PATCH IN LICHEN SCLEROSUS

Loss of vulval structures. Very pigmented area near clitoris looks raised. Raised area left posterior labia. Scarred split perineal and perianal skin.



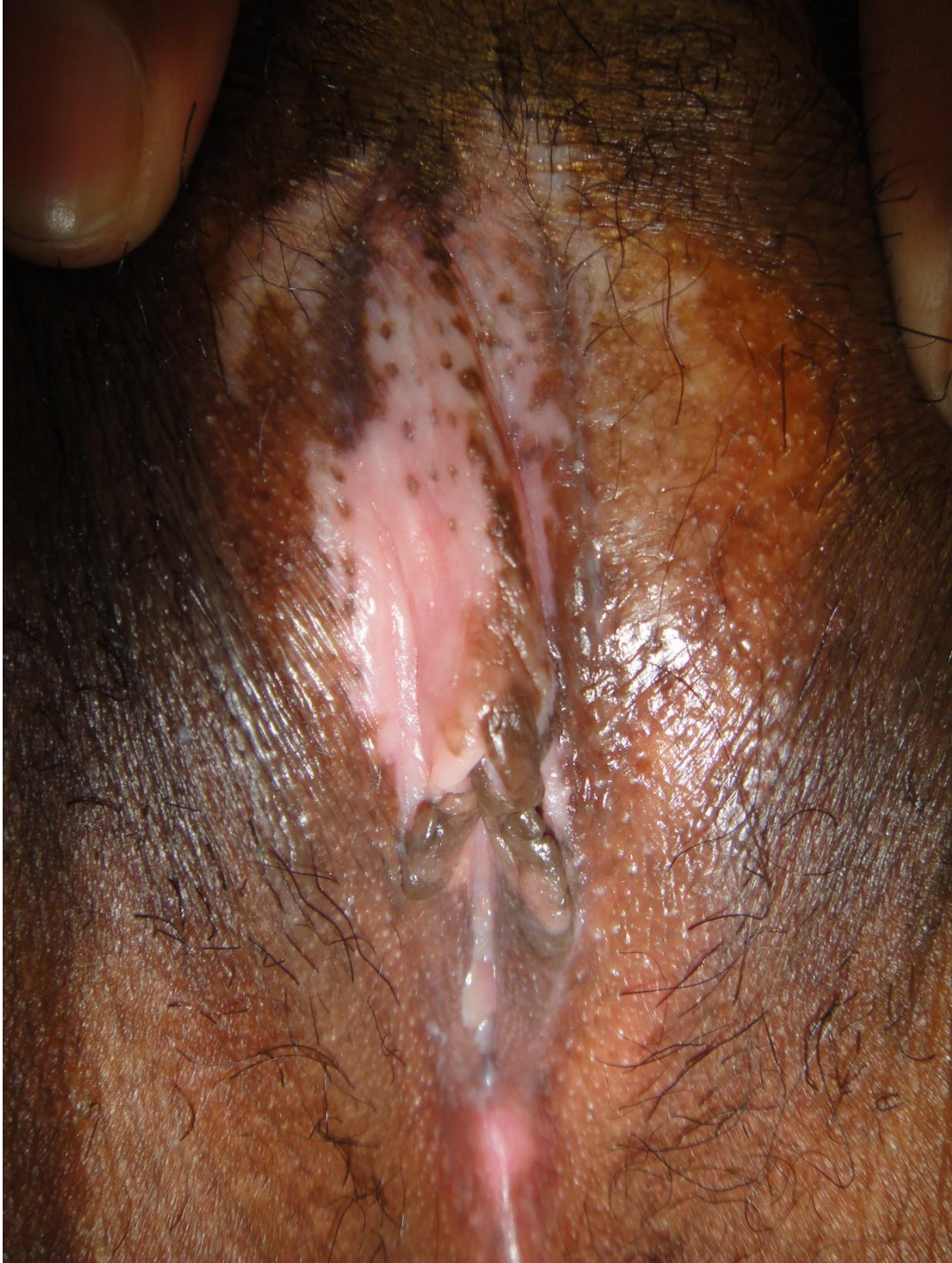

*Image subject to copyright - reprinted with kind permission of the owner*