

LICHEN PLANUS 8

LP LIPS

Pallor of lower lip due to LP. This patient would need a biopsy to exclude dysplasia as there is some scale/ hyperkeratosis. Actinic (solar) damage can present in this way.



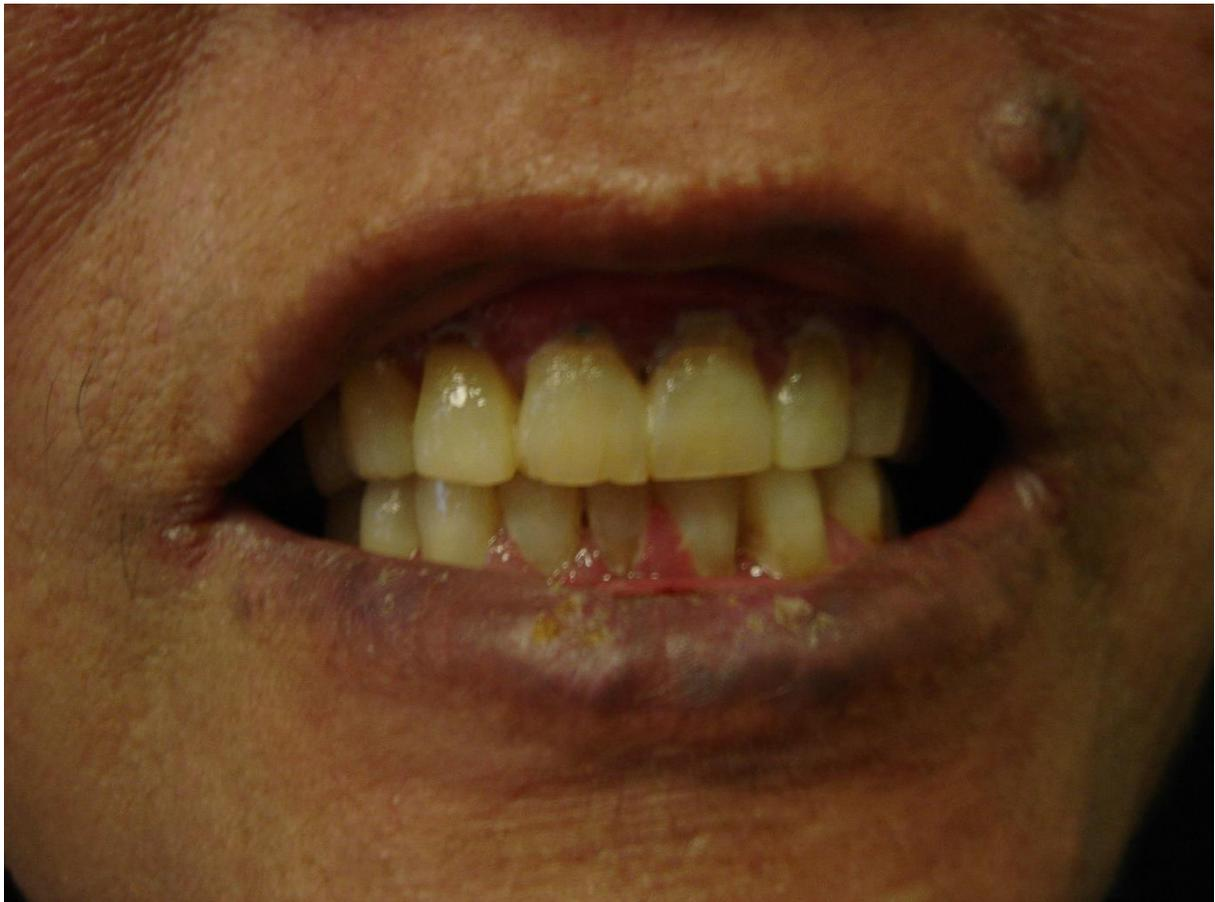

Image subject to copyright - reprinted with kind permission of the owner