LICHEN PLANUS 7

CLASSICAL LP OF INGUINAL REGION

This is typical, classical LP with violaceous flat-topped papules with reticulations on top (Wickham striae). This often leaves temporary post inflammatory pigmentation (brown). Self-limiting.

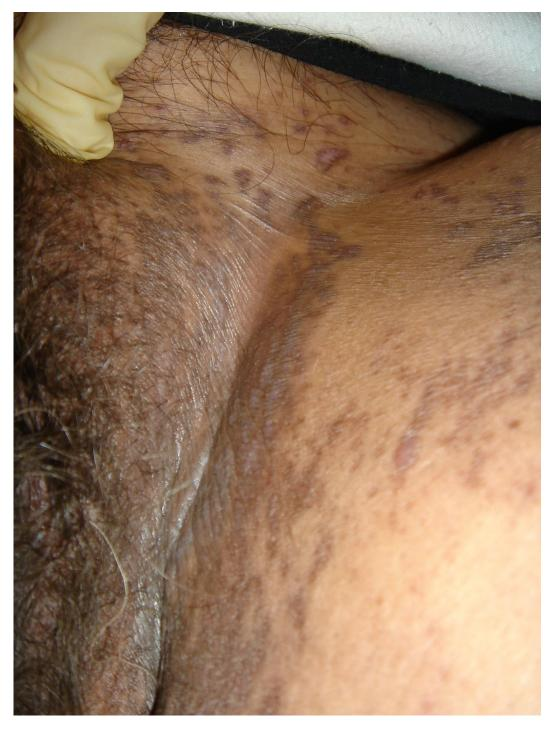

Image subject to copyright - reprinted with kind permission of the owner