

LICHEN PLANUS 6

MIXED LP / LS

There are erosions around the introitus arising on a background of pallor typical of LS. Lichen sclerosis may progress to lichen planus or the two conditions may present together. LS and LP may represent a spectrum of disease.



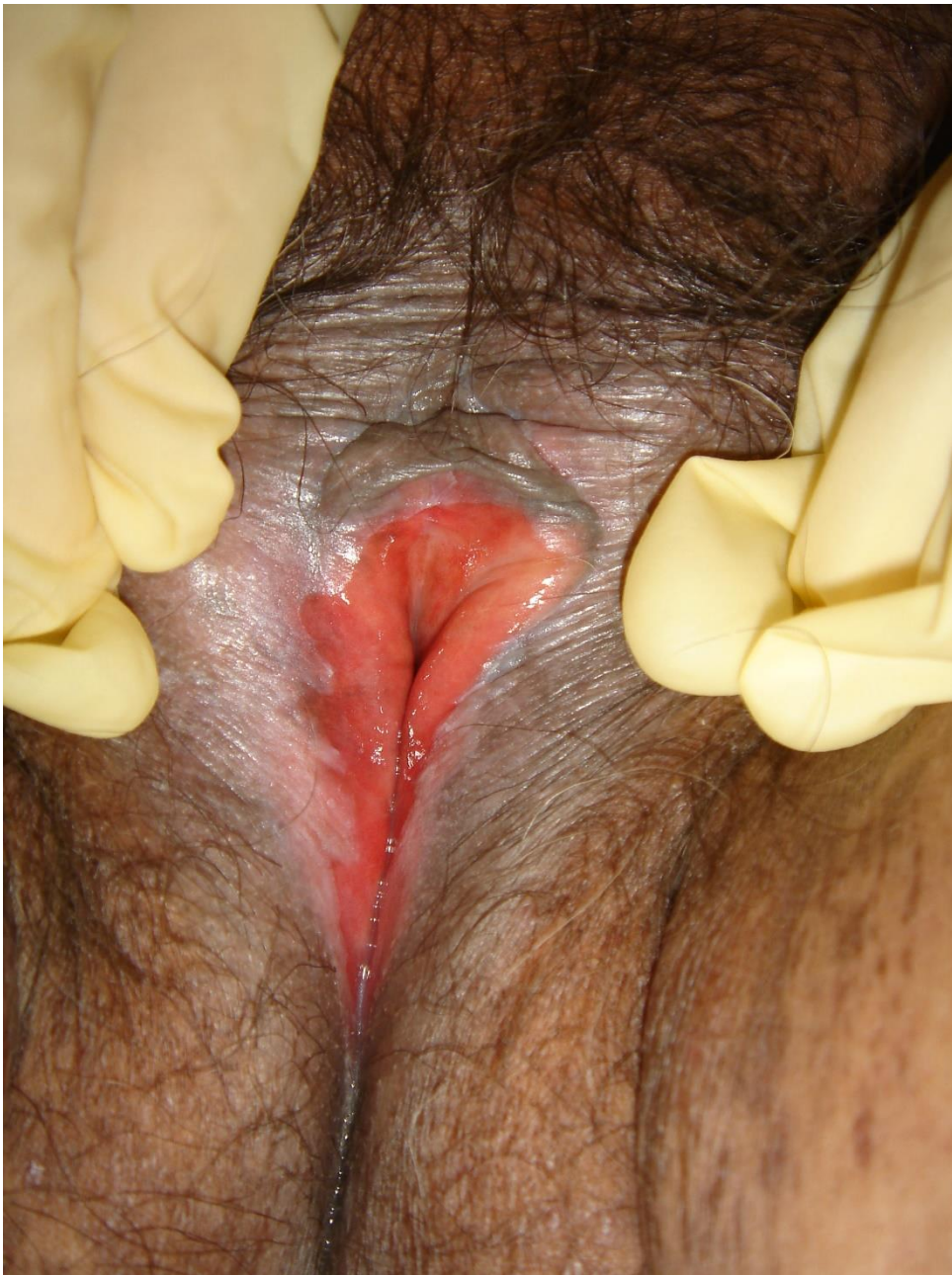

Image subject to copyright - reprinted with kind permission of the owner