LICHEN PLANUS 5

MUCOSAL SCARRING LP

There is erythema extending into the vagina. This patient will probably require vaginal examination and treatment with intravaginal steroids plus dilators to prevent scarring.

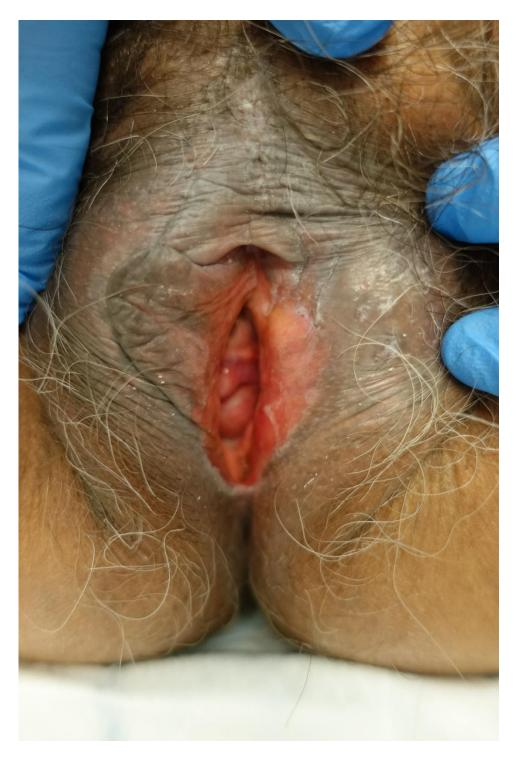

Image subject to copyright - reprinted with kind permission of the owner