

LICHEN PLANUS 4

LP / LS

Here there is a mixed picture of erosive LP and Lichen Sclerosus,
This patient requires biopsies to exclude VIN.



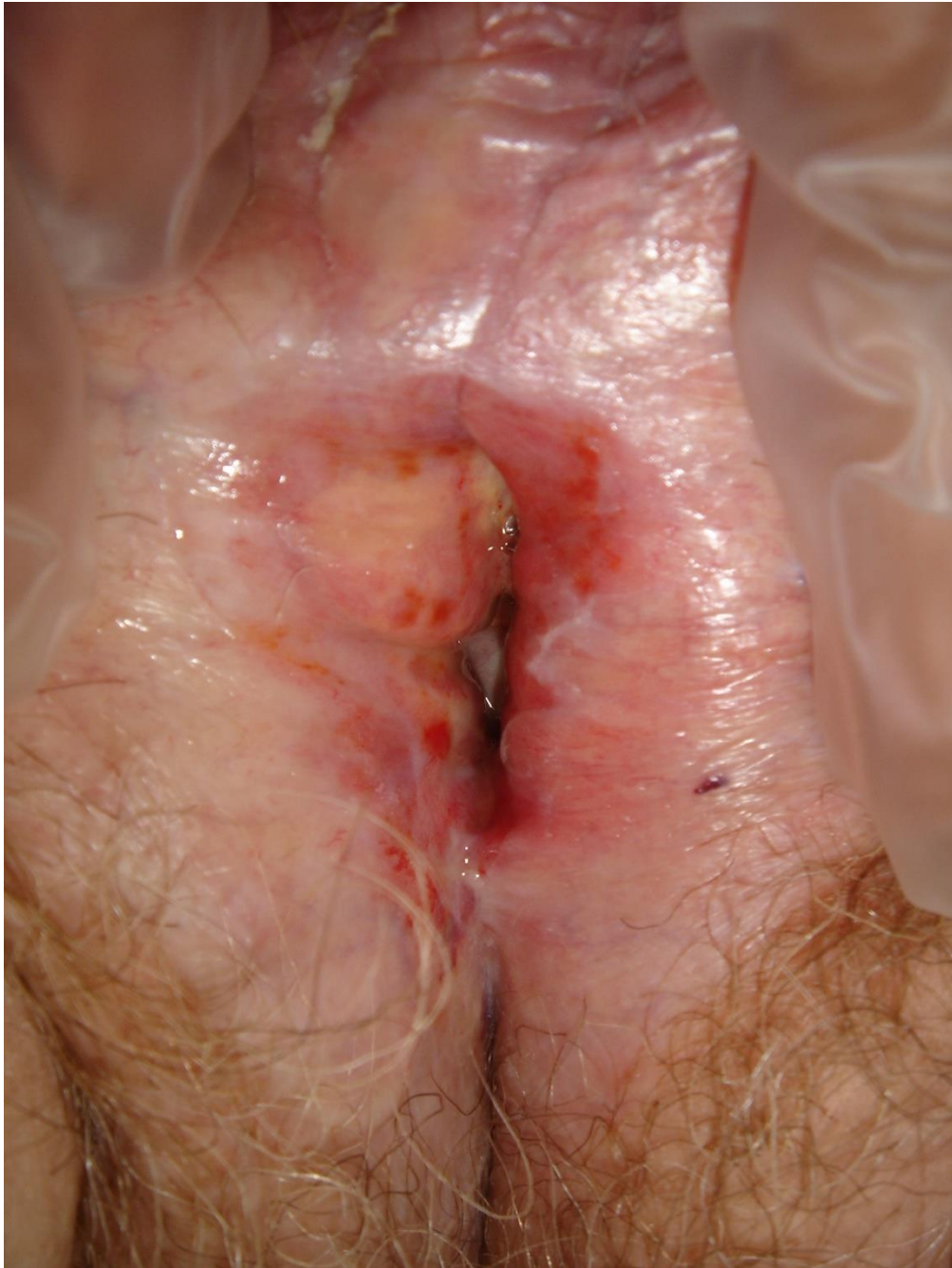

Image subject to copyright - reprinted with kind permission of the owner