

LICHEN PLANUS 2

CLASSICAL LP

Classical LP also termed Papulosquamous LP. Lacy white changes are observed. This type of LP is usually self-limiting and is treated with topical steroid for a few weeks. Long term follow up is not necessary.



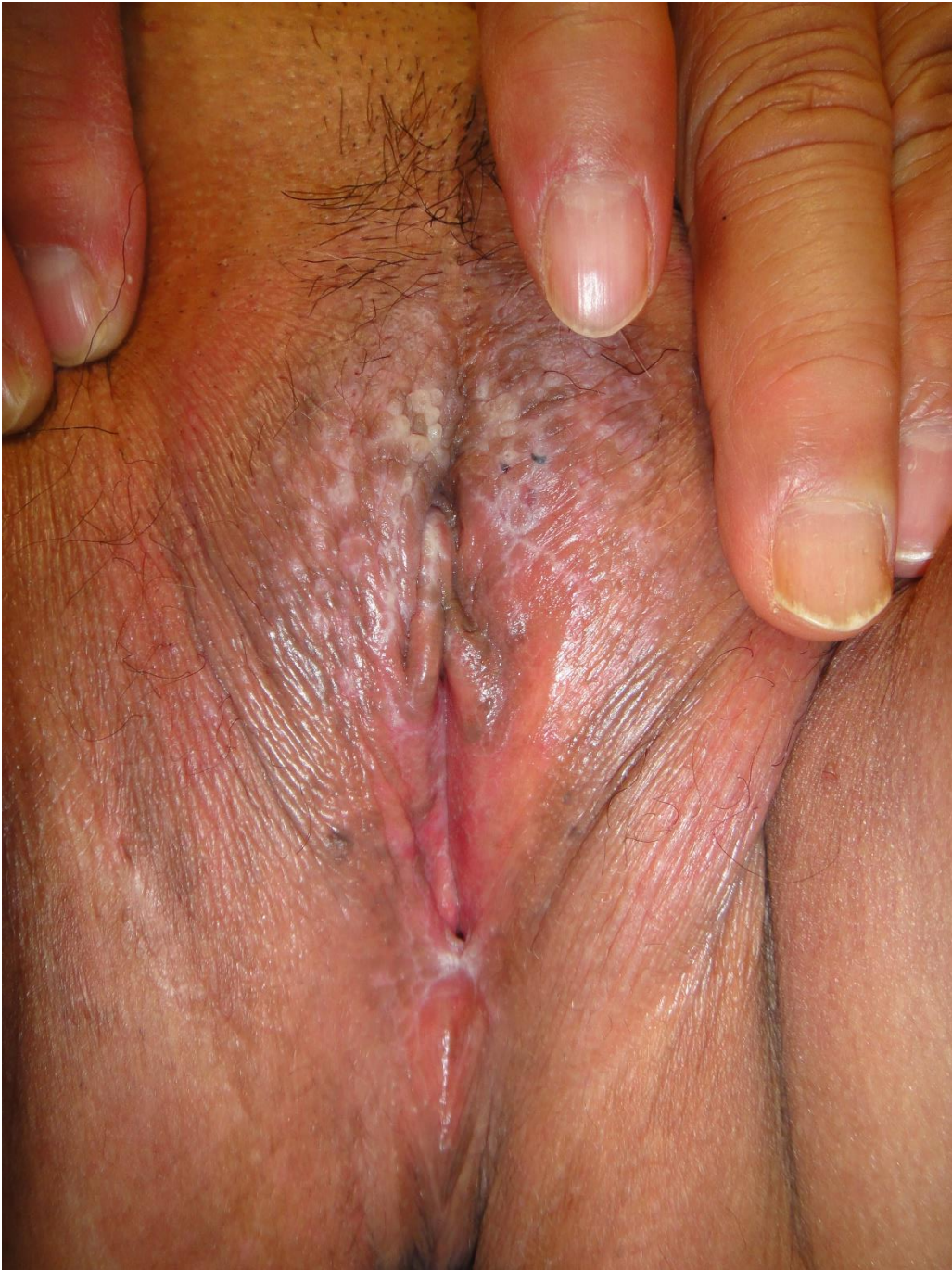

Image subject to copyright - reprinted with kind permission of the owner