

LICHEN PLANUS 11

CLASSICAL VULVAL LP

Reticulated pallor.

There is a suspicion of hyperkeratosis on the left side so a biopsy may be required for diagnosis.



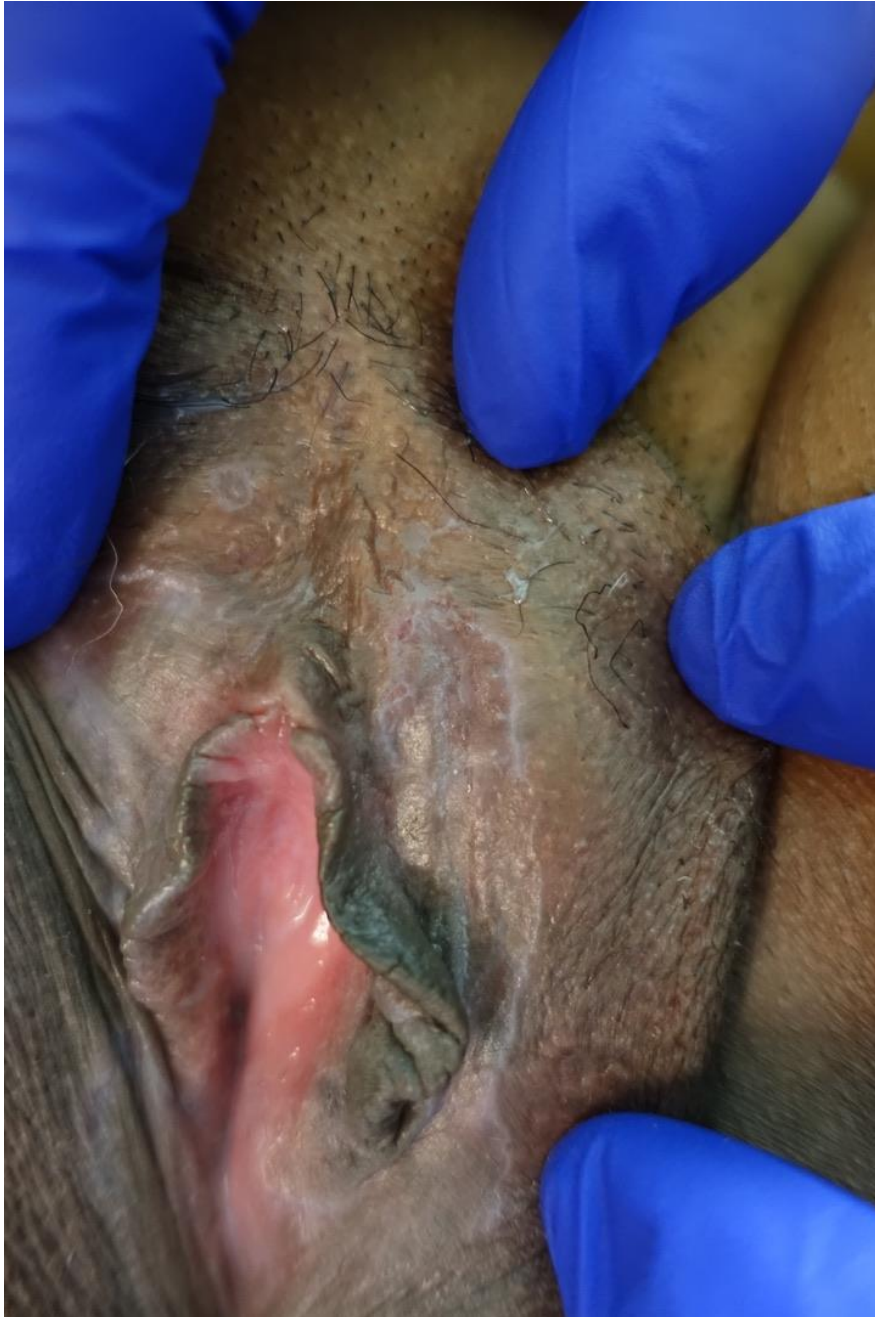

Image subject to copyright - reprinted with kind permission of the owner