

LICHEN PLANUS 10

ORAL LP

White plaque on buccal mucosa with lacy changes typical of LP.
Plaques may sometimes erode. Also check the tongue and gingival mucosa.
Ask about swallowing difficulties (oesophageal LP).



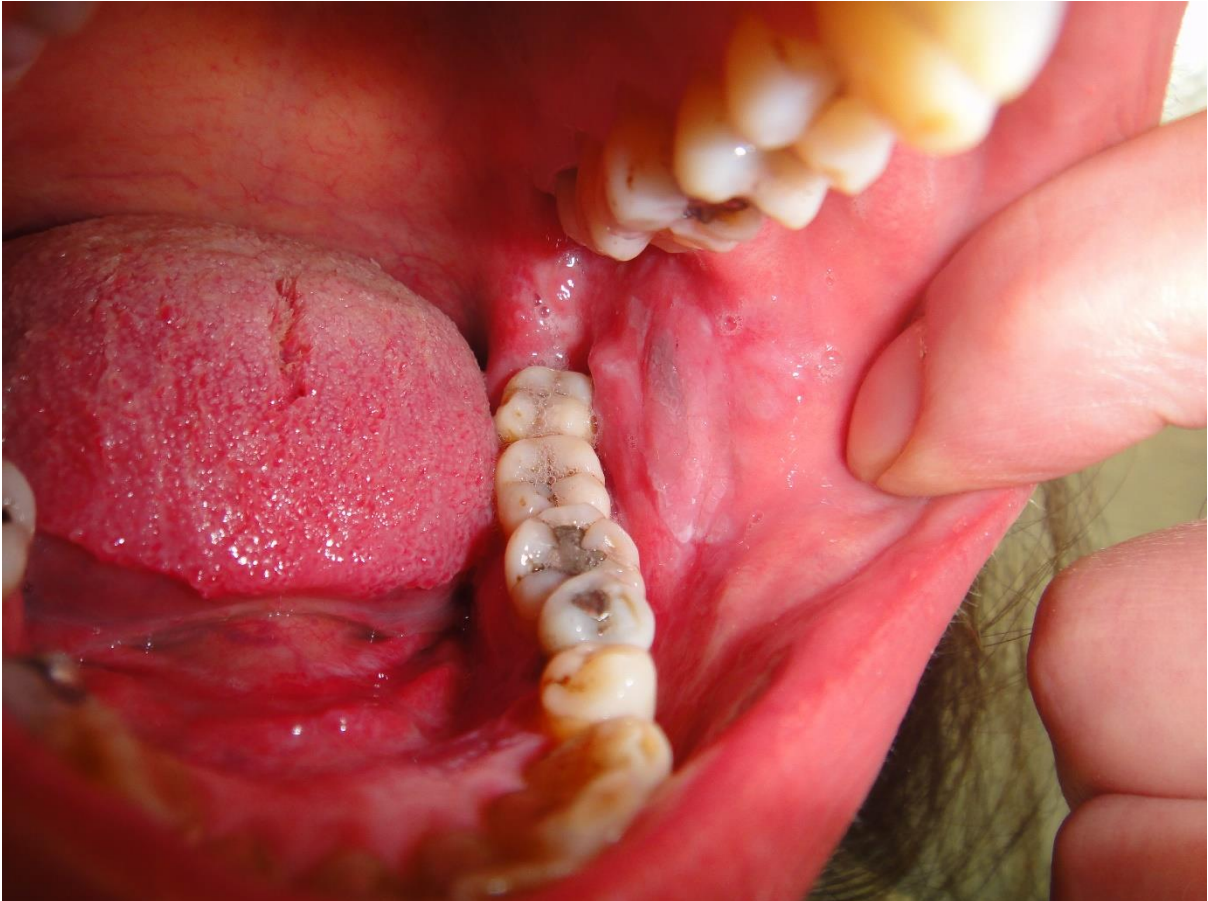

Image subject to copyright - reprinted with kind permission of the owner