

LICHEN PLANUS 1

MUCOSAL LP WITH SCARRING

Lichen Planus with glazed erythema on left side of introitus with unilateral scarring.
There is loss of the left labium minus.
A vaginal examination is necessary to assess for vaginal involvement and scarring.



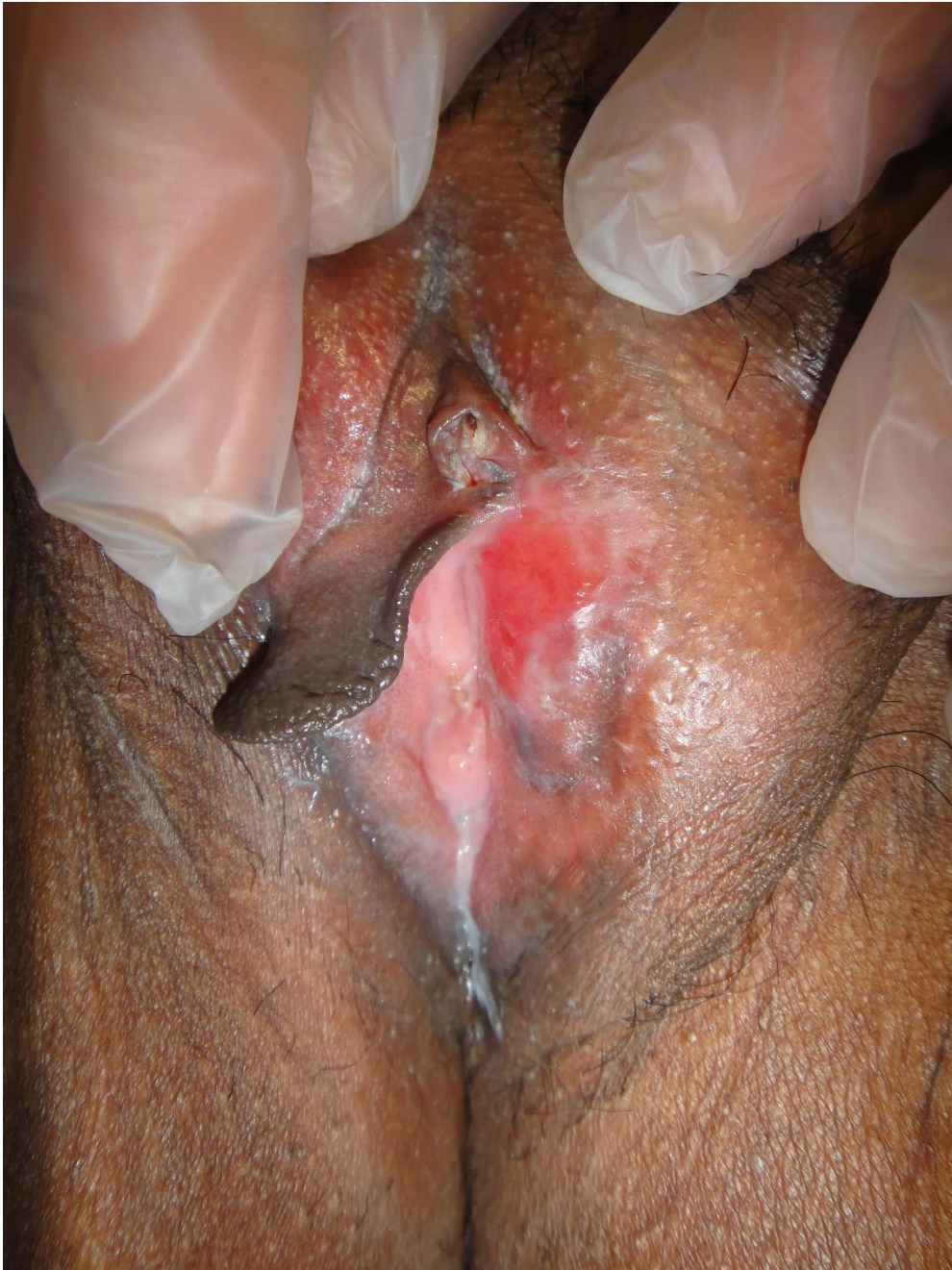

Image subject to copyright - reprinted with kind permission of the owner